ANATOMIA CIRÚRGICA DO FÍGADO



 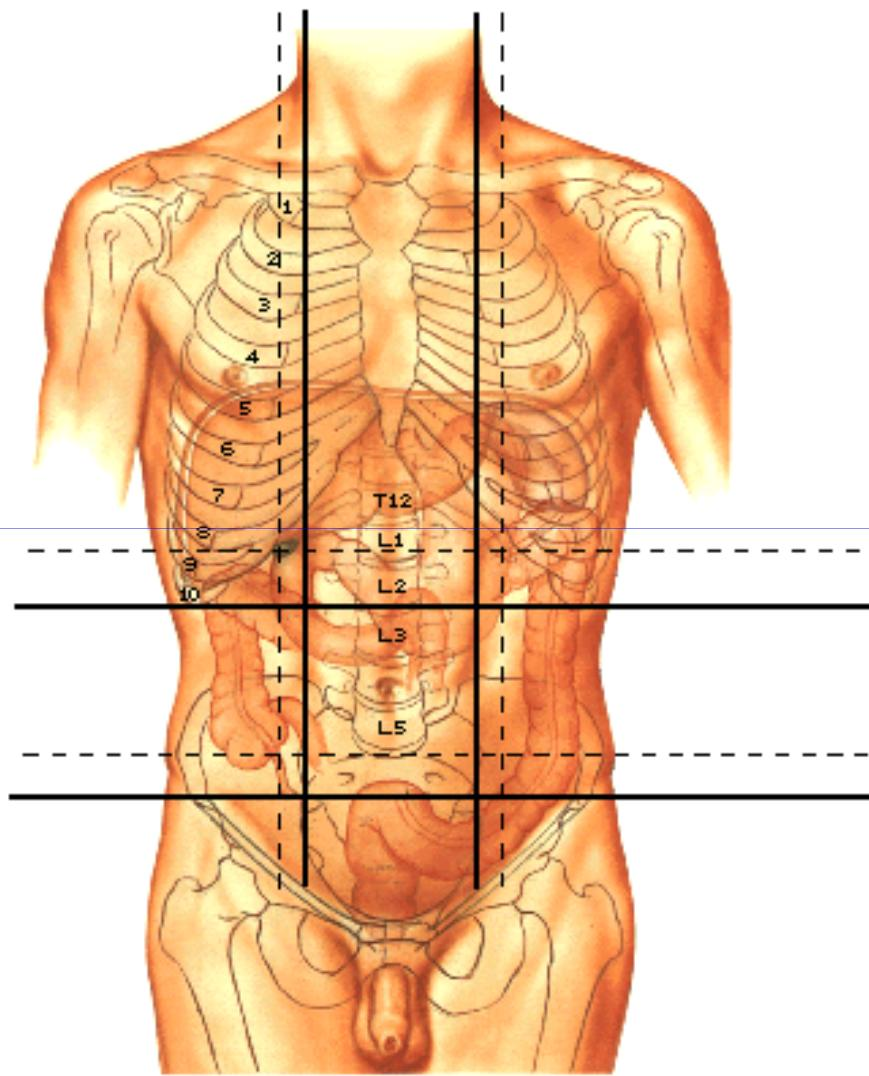  Netter
© CIBA-GEIGY



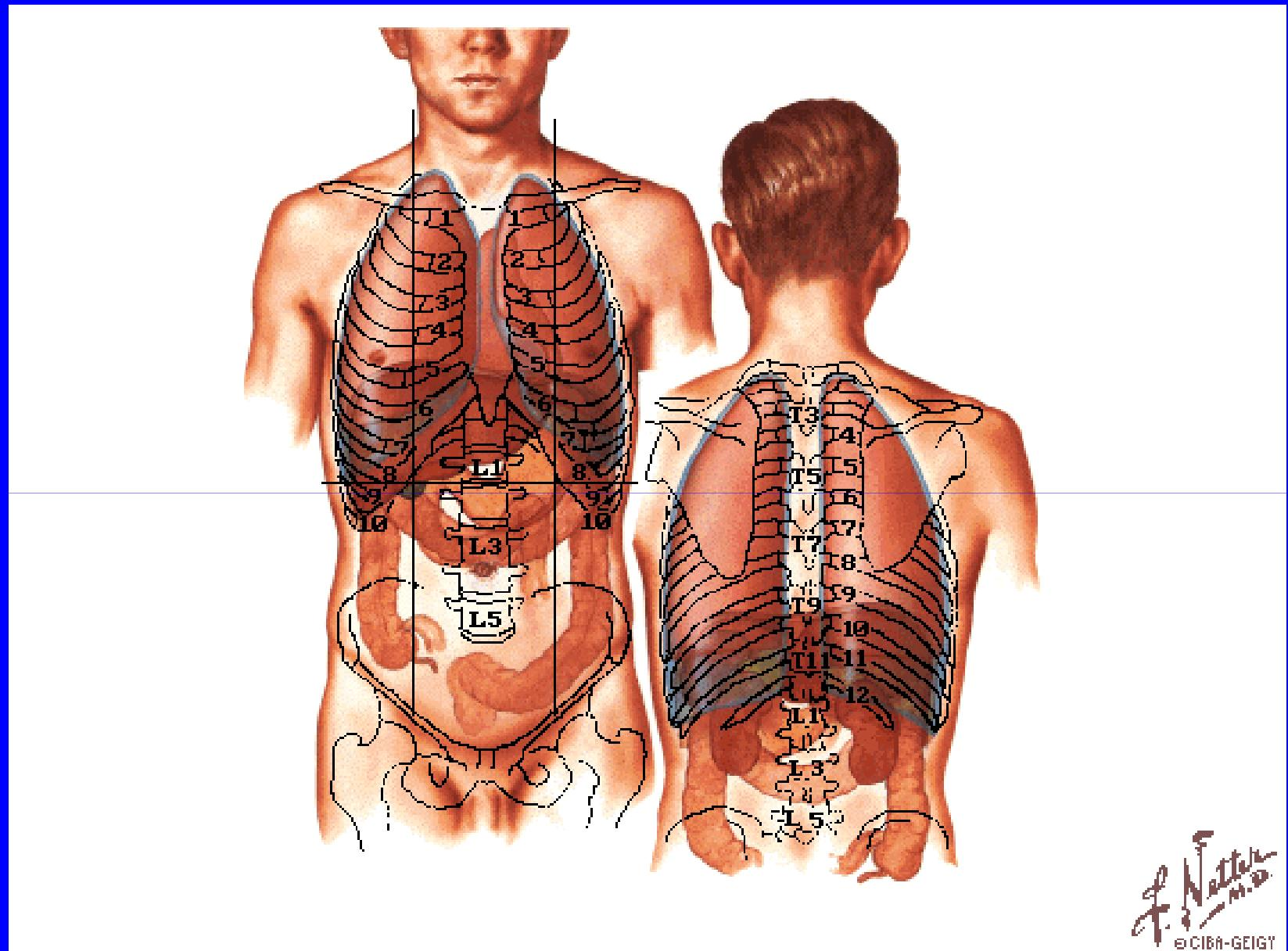

L. Nettie
© CIBA-GEIGY



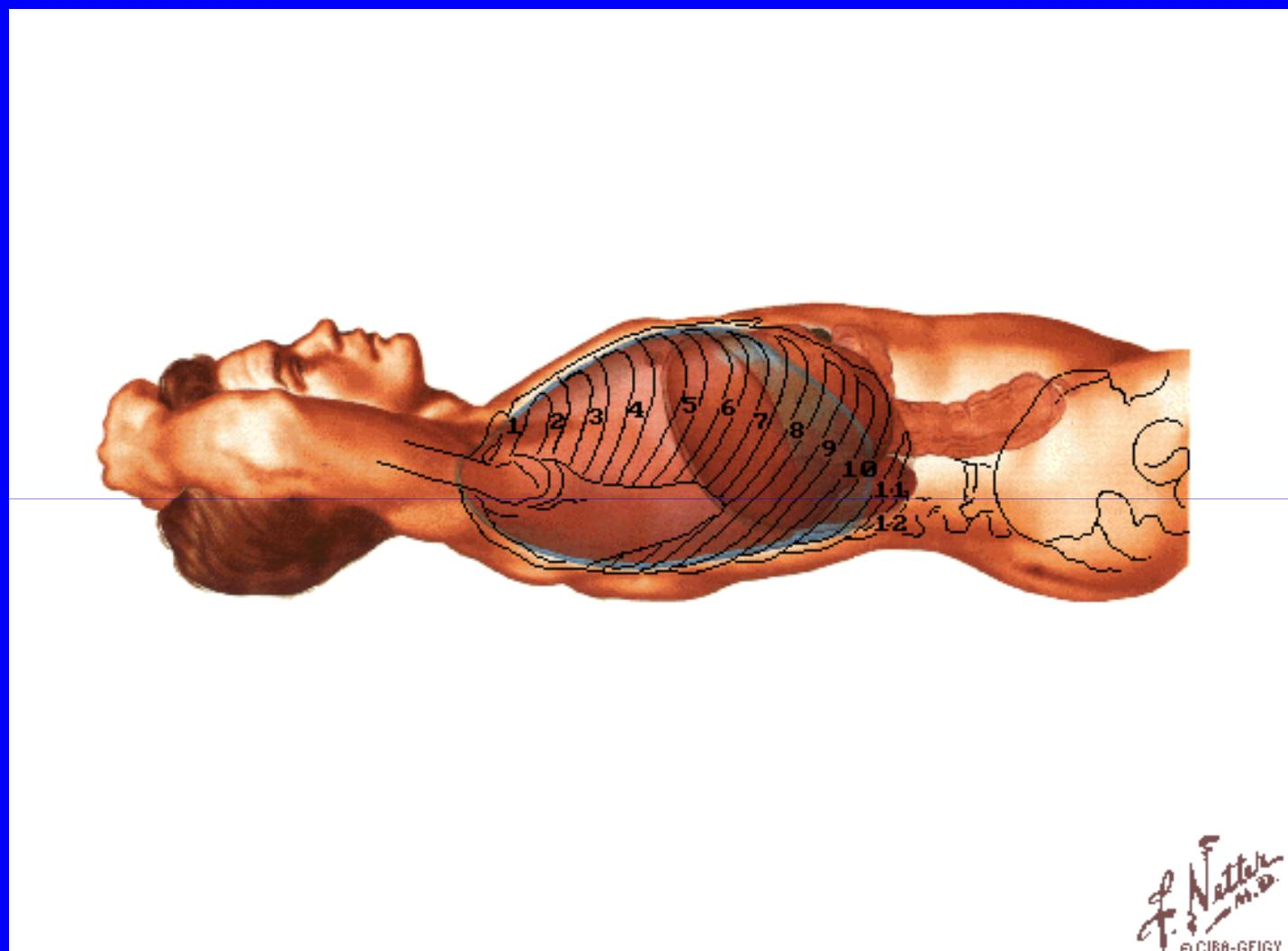

Ciba-Geigy



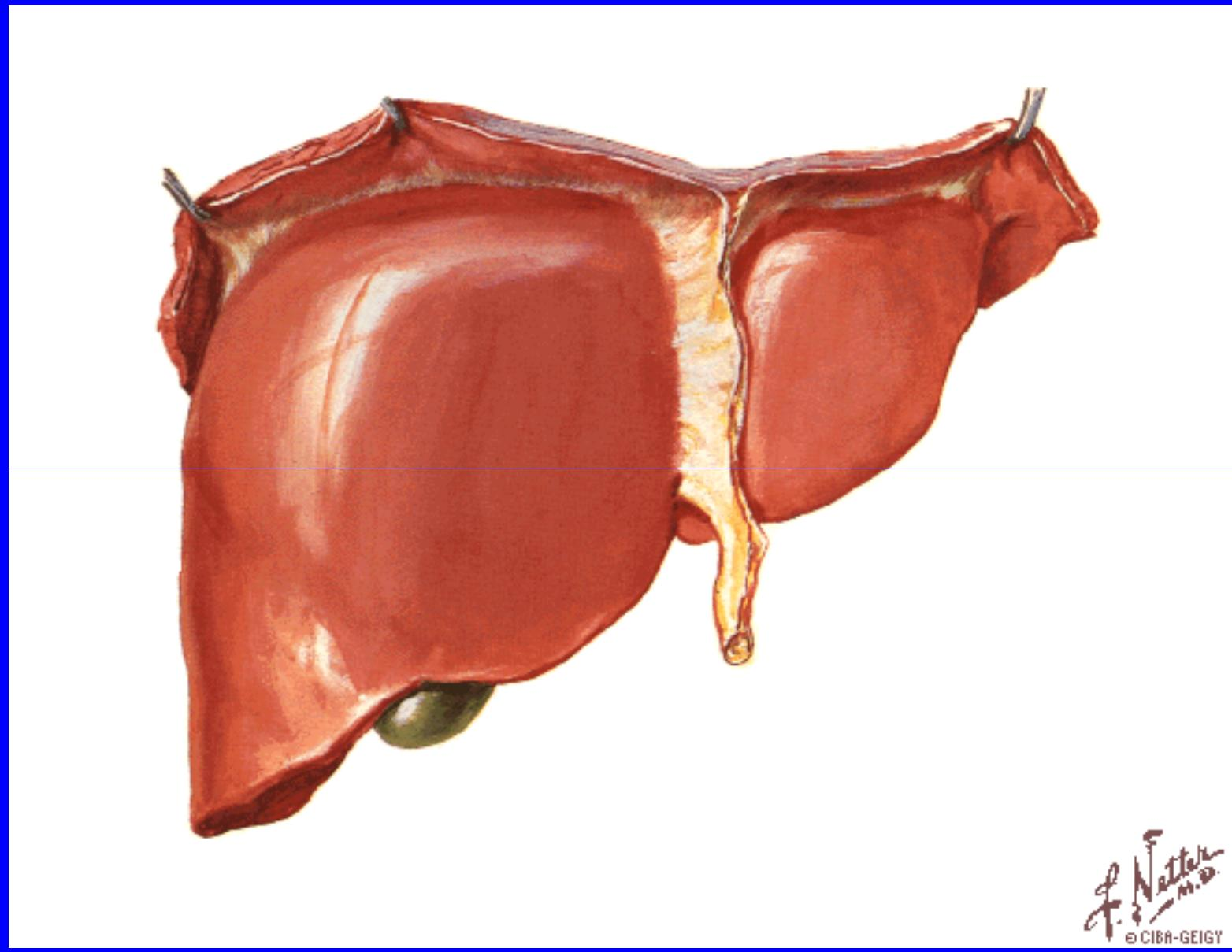

J. Nettler
© CIBA-GEIGY



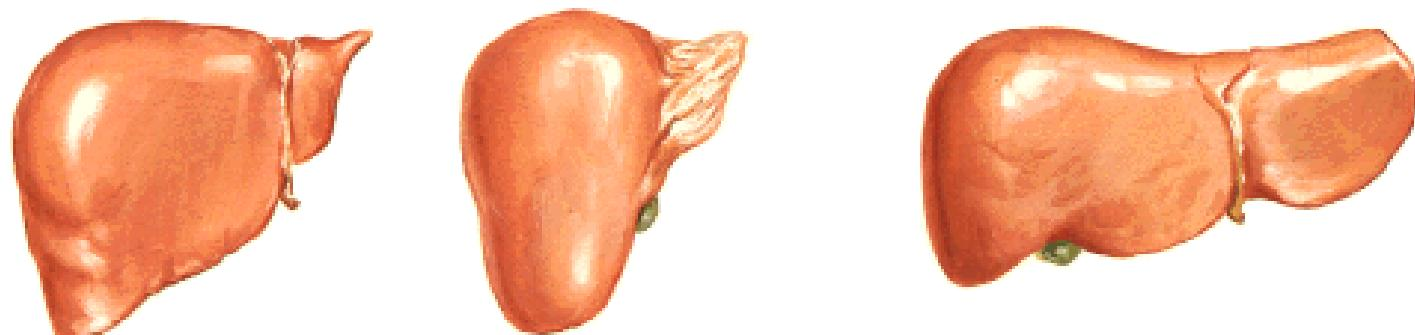

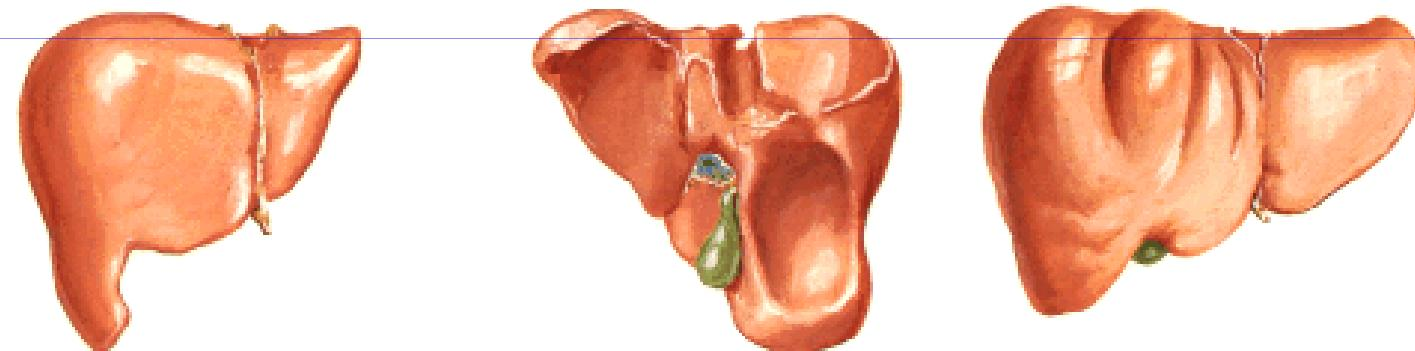

F. Netter M.D.
© CIBA-GEIGY



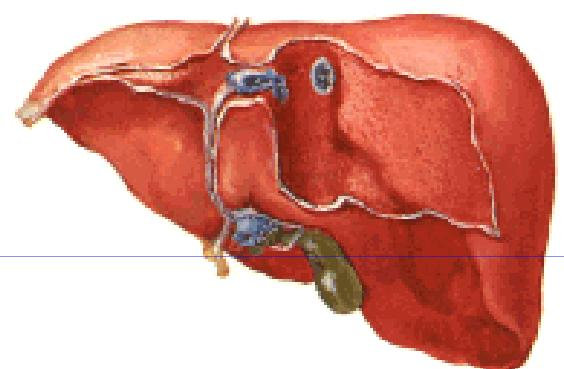

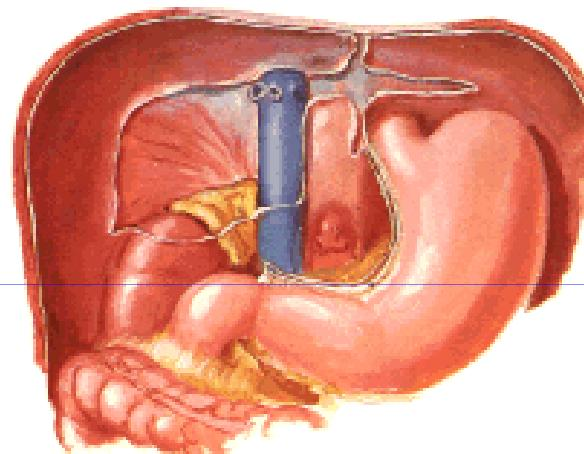

J. F. Nettels
M.D.
© CIBA-GEIGY



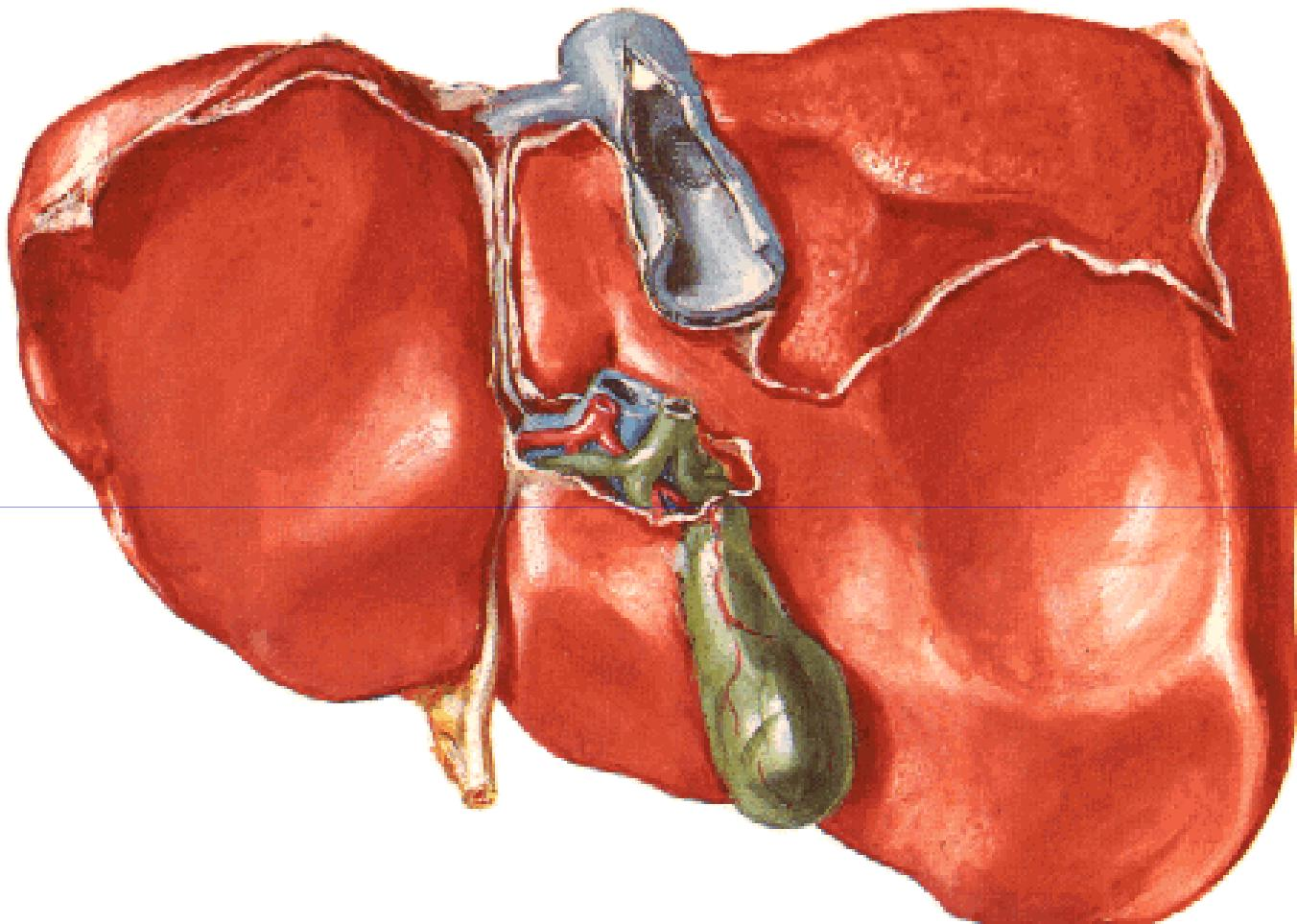

J. Nettler
© CIBA-GEIGY



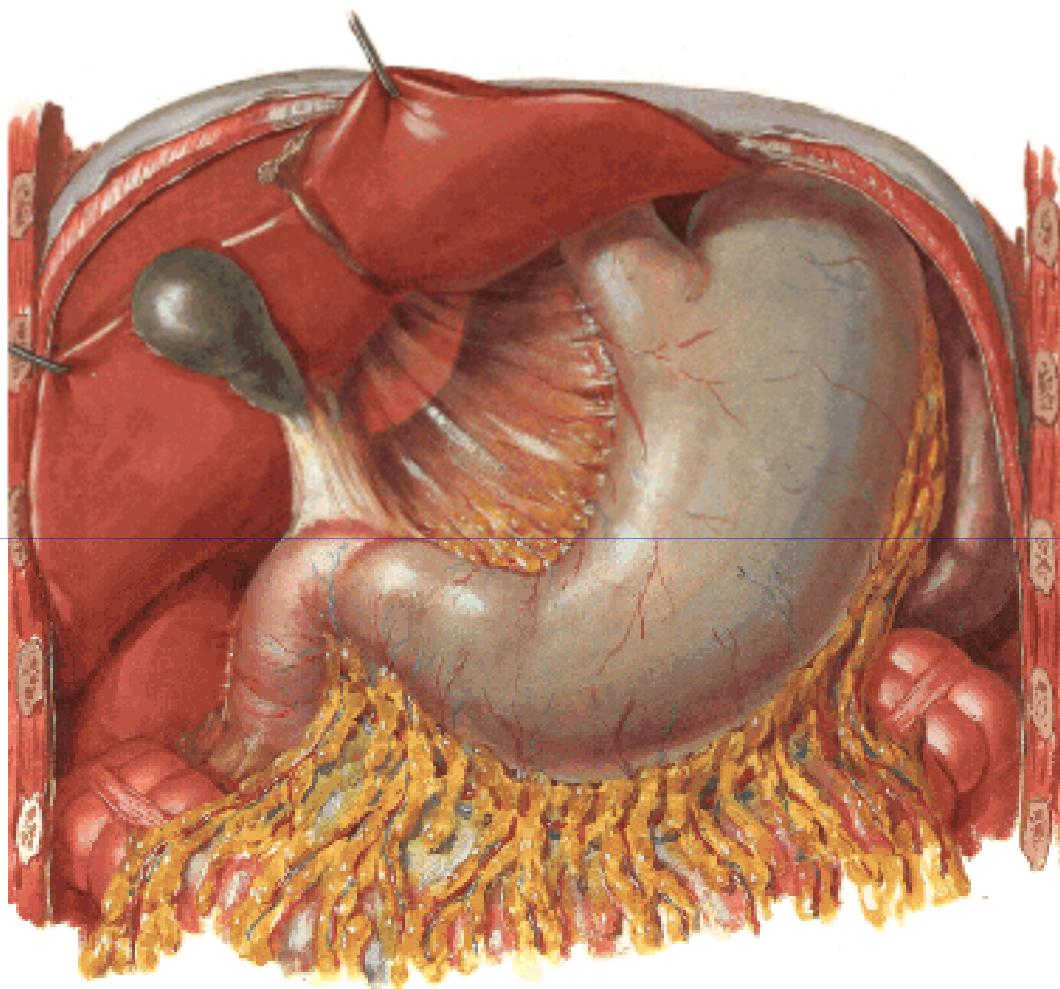

F. Netter
M.D.
© CIBA-GEIGY



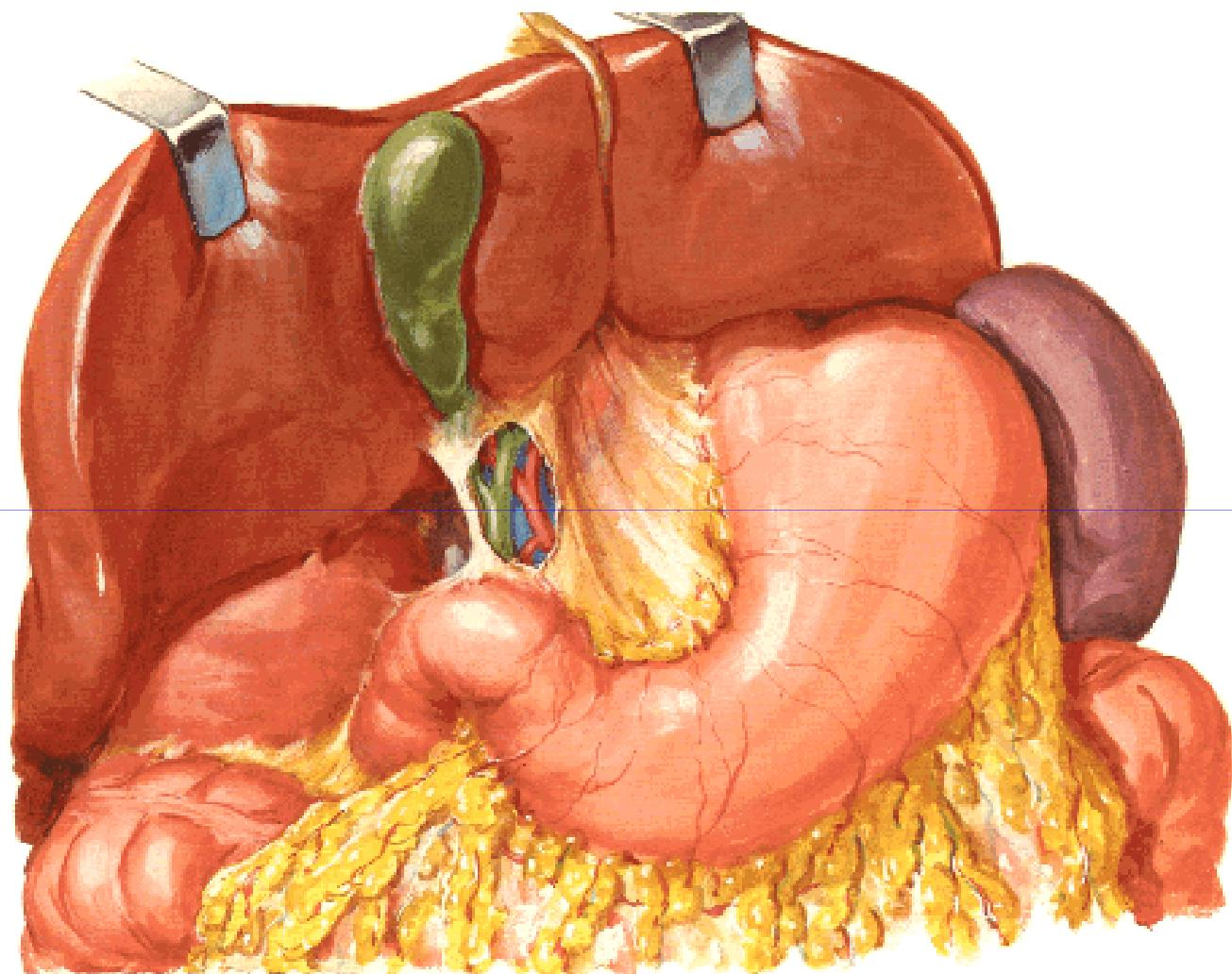

J. Nettekoven
© CIBA-GEIGY



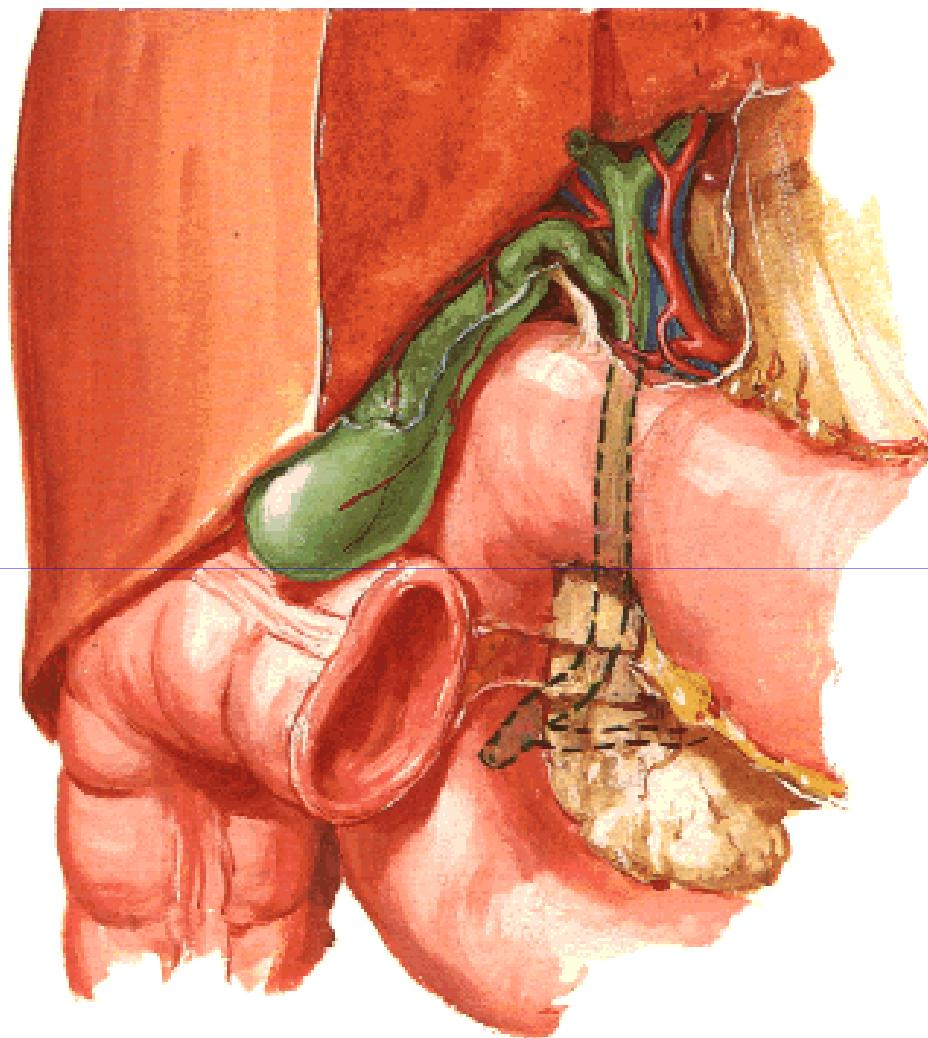

J. Nettles
M.D.
© CIBA-GEIGY



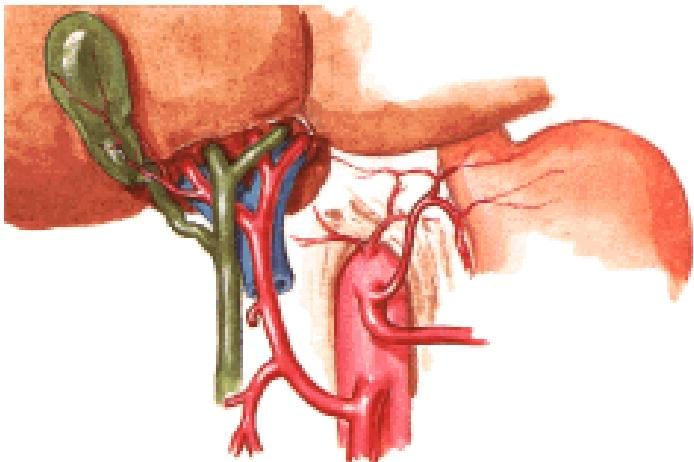

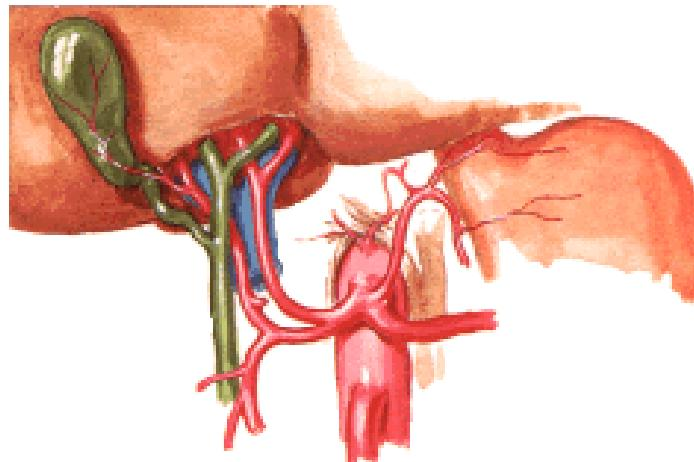

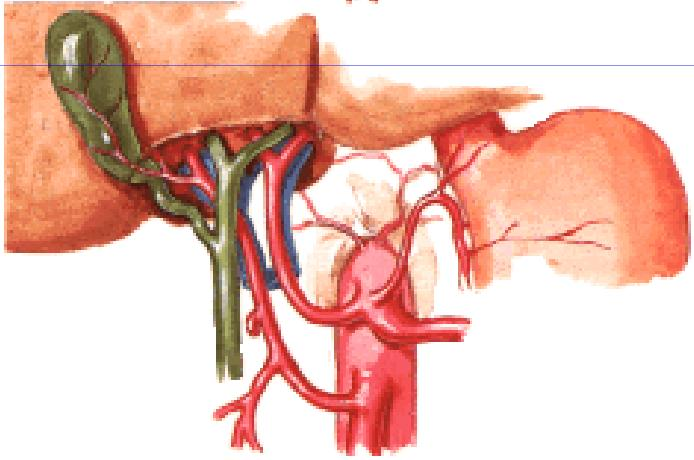

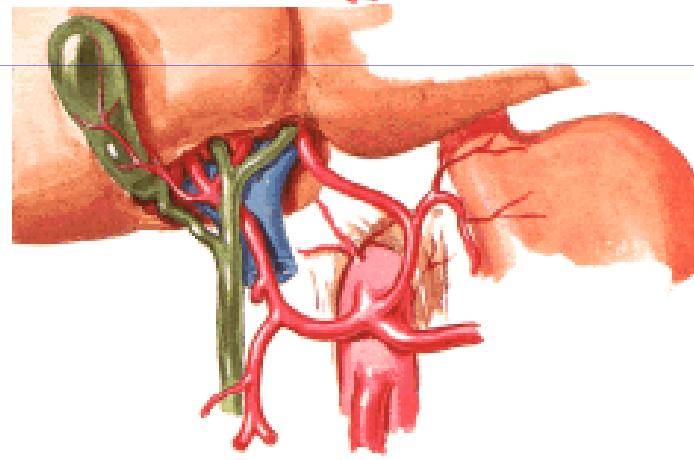

F. Netter
M.D.
© CIBA-GEIGY



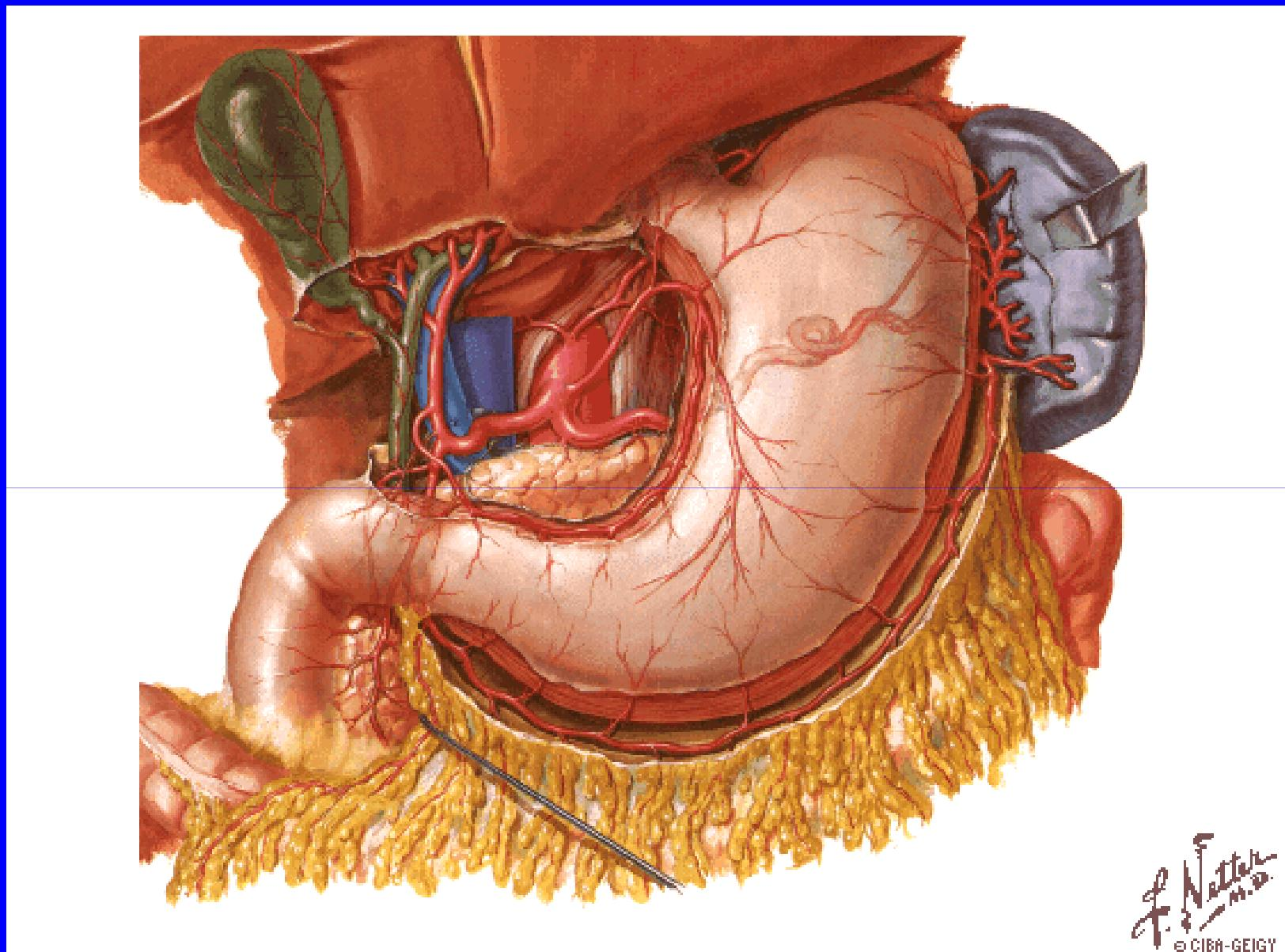

A. Netter
M.D.
© CIBA-GEIGY



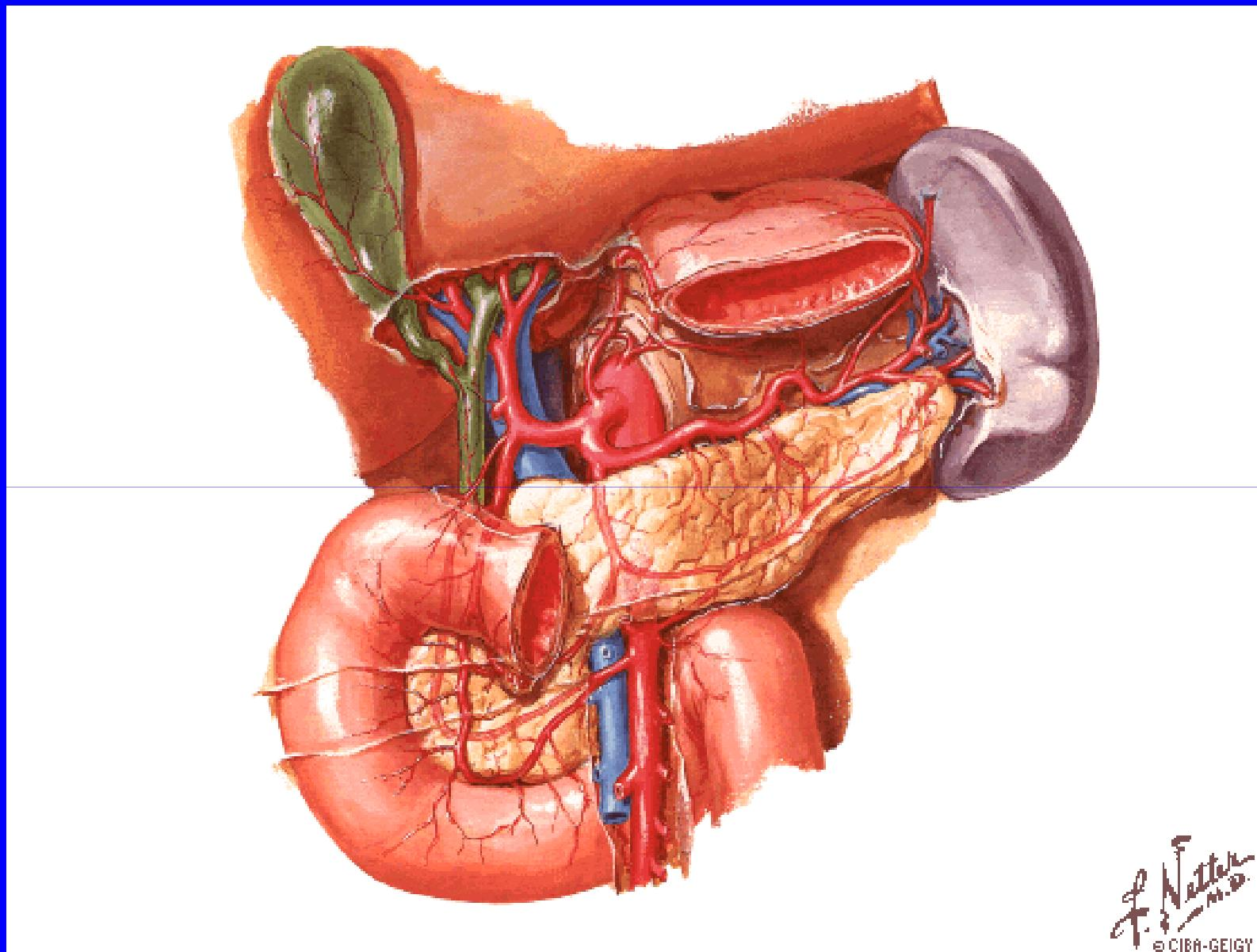

L. Nettekoven
© CIBA-GEIGY



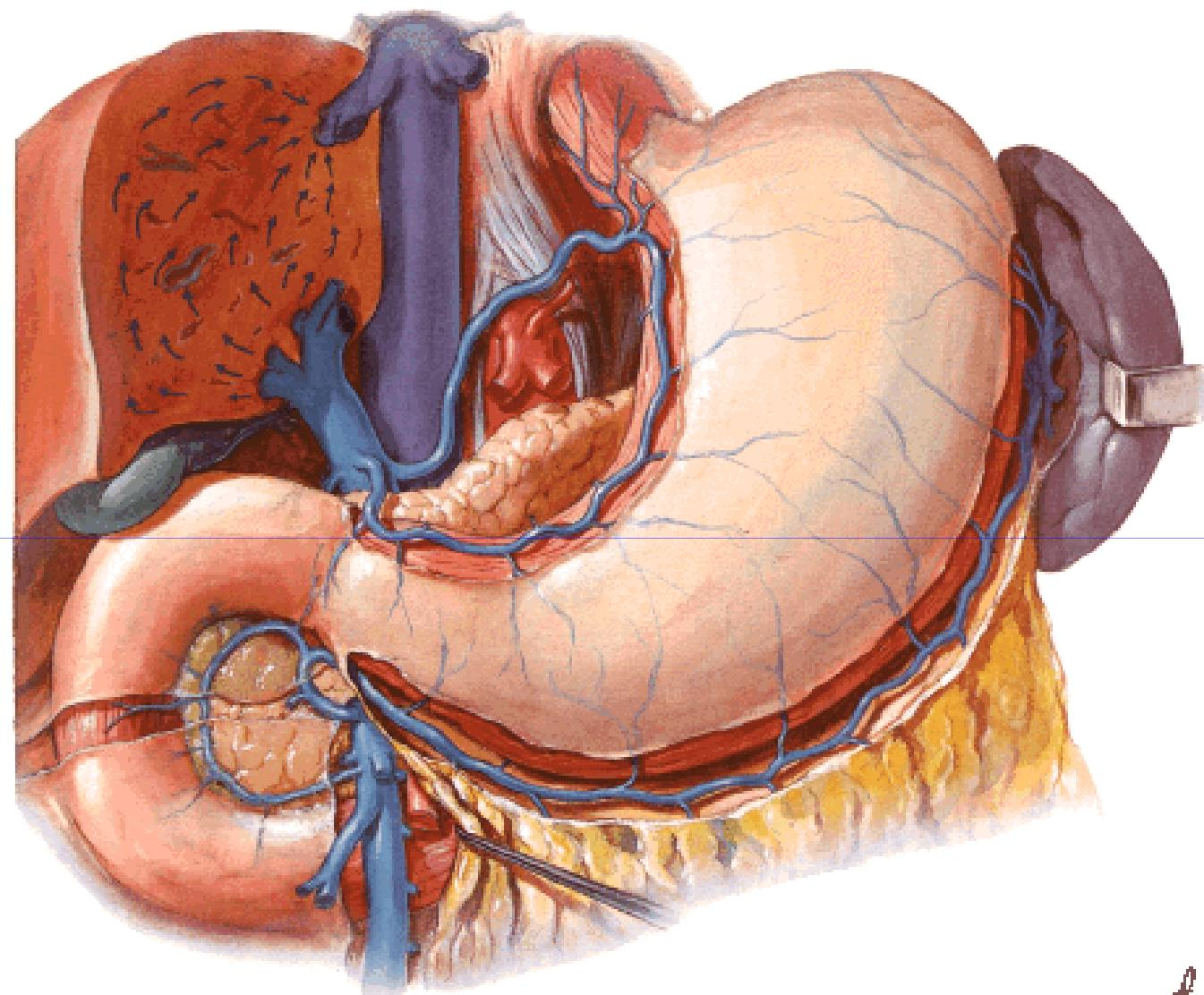

J. Nettekoven
© CIBA-GEIGY



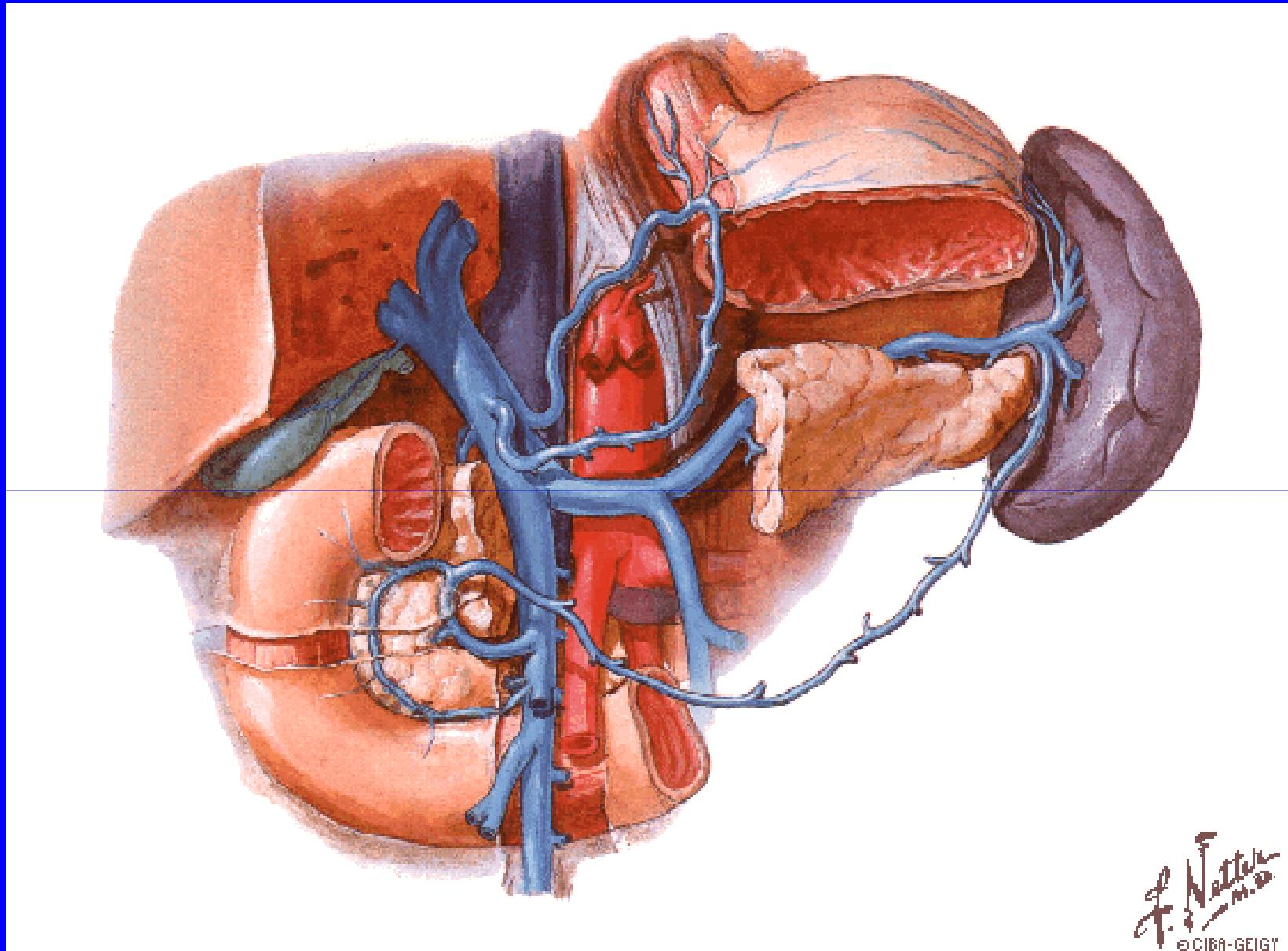

J. Nettekoven
© CIBA-GEIGY

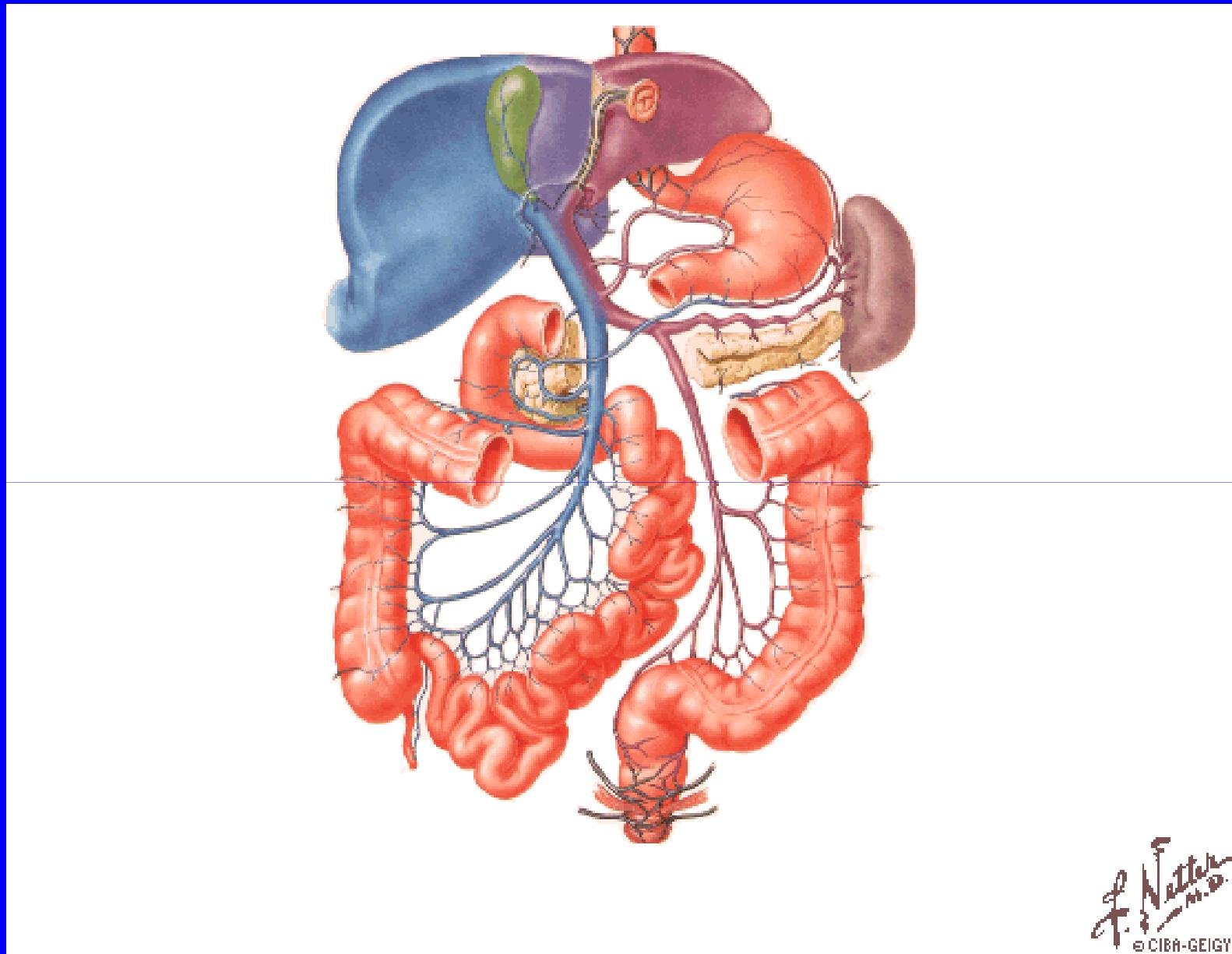

L. Nettekoven
© CIBA-GEIGY

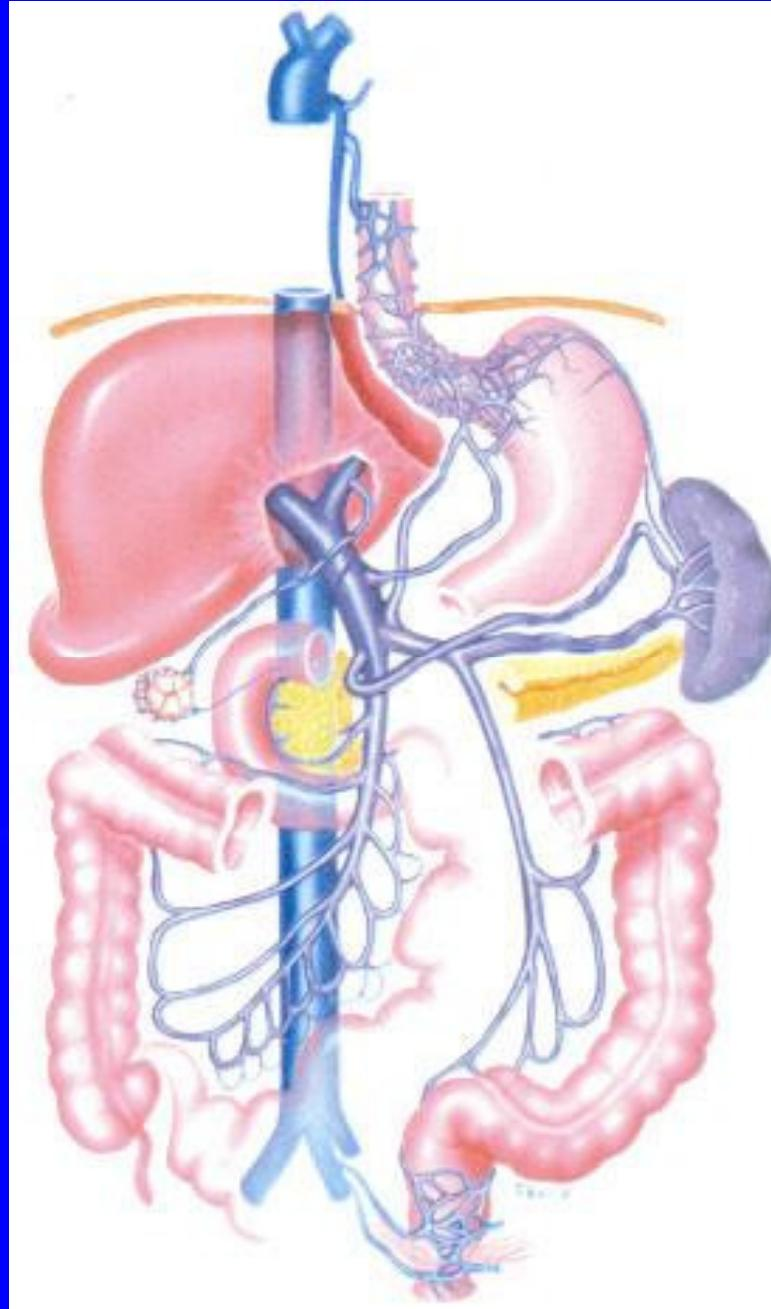

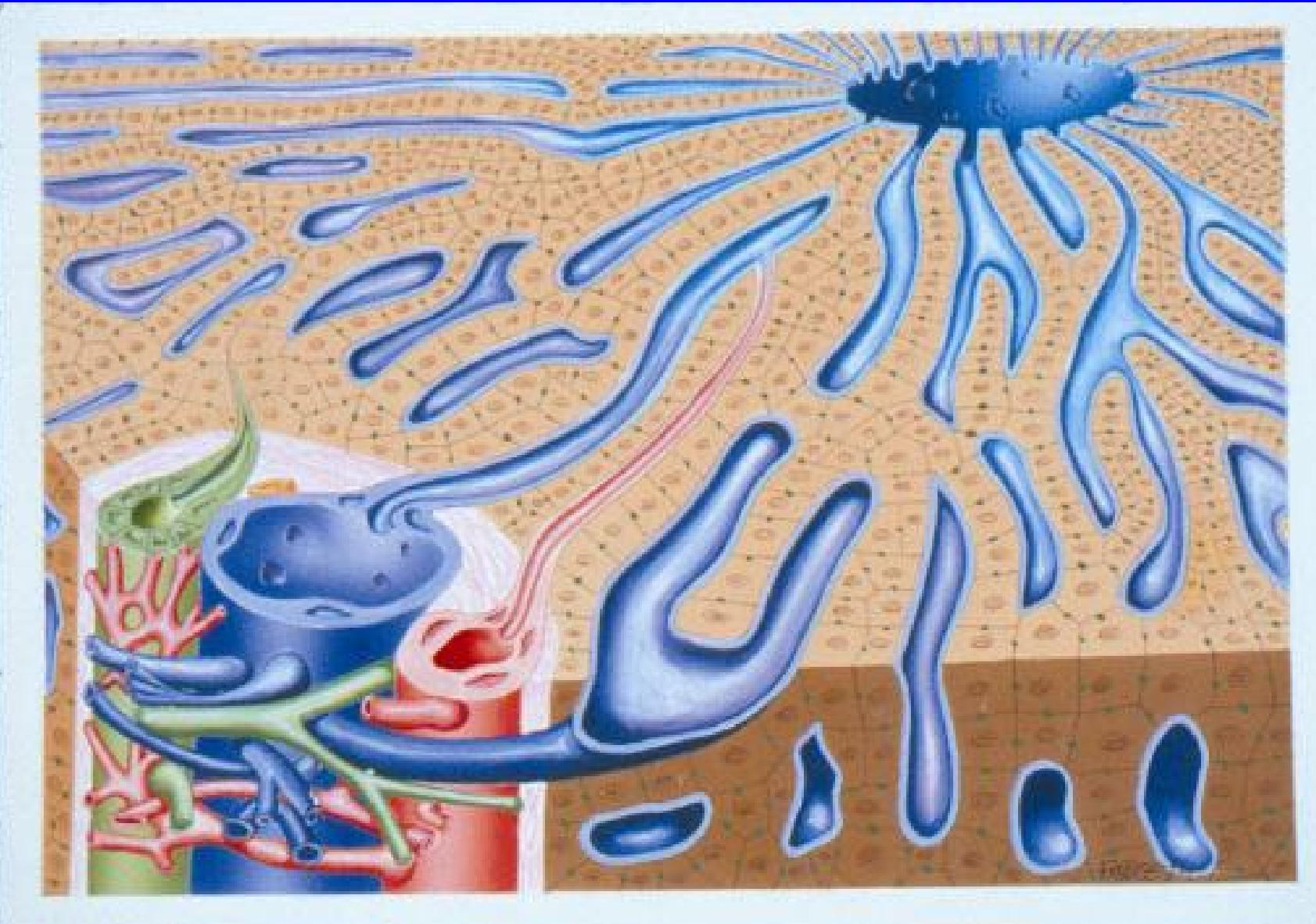

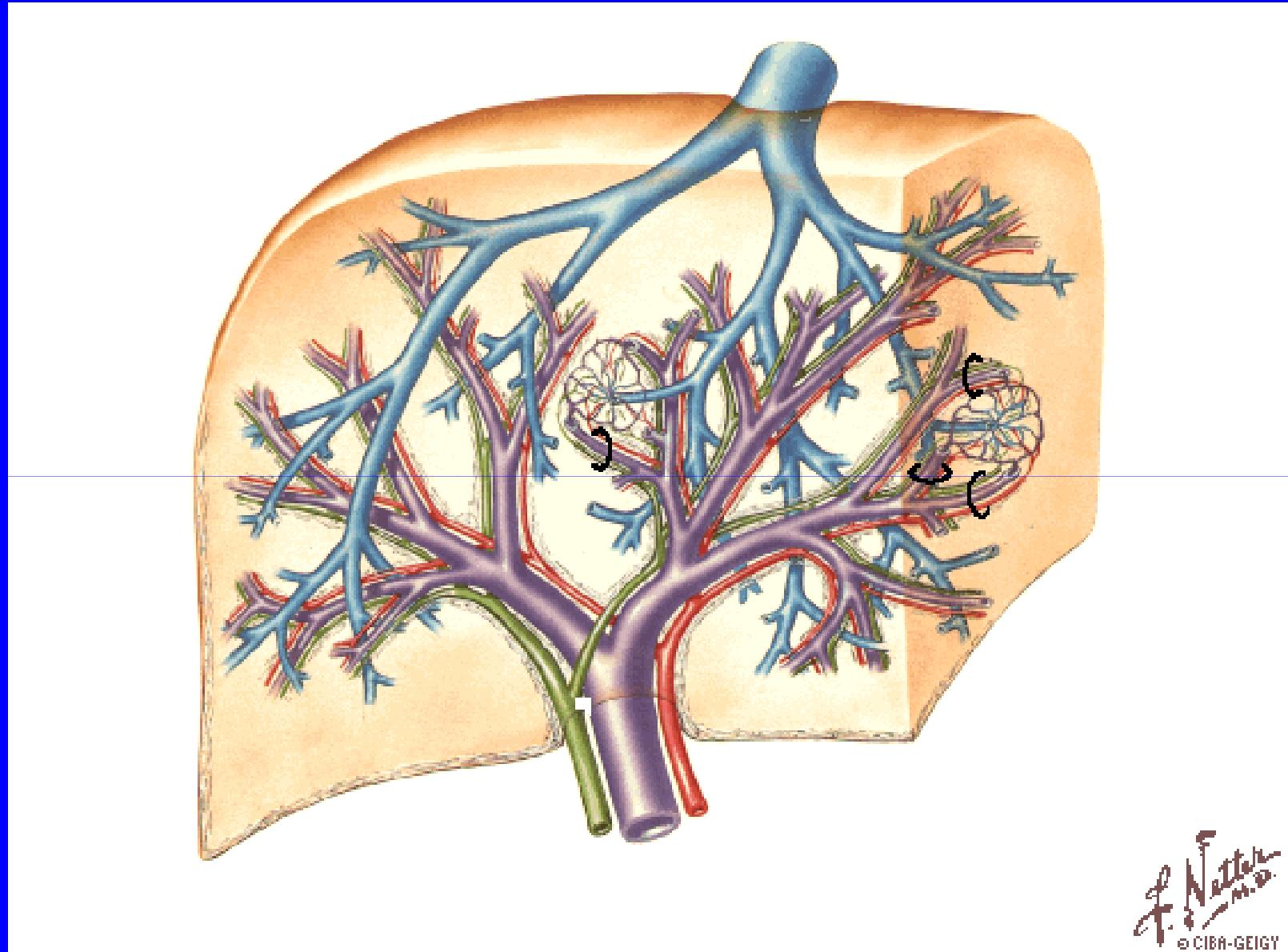

F. Netter M.D.
© CIBA-GEIGY



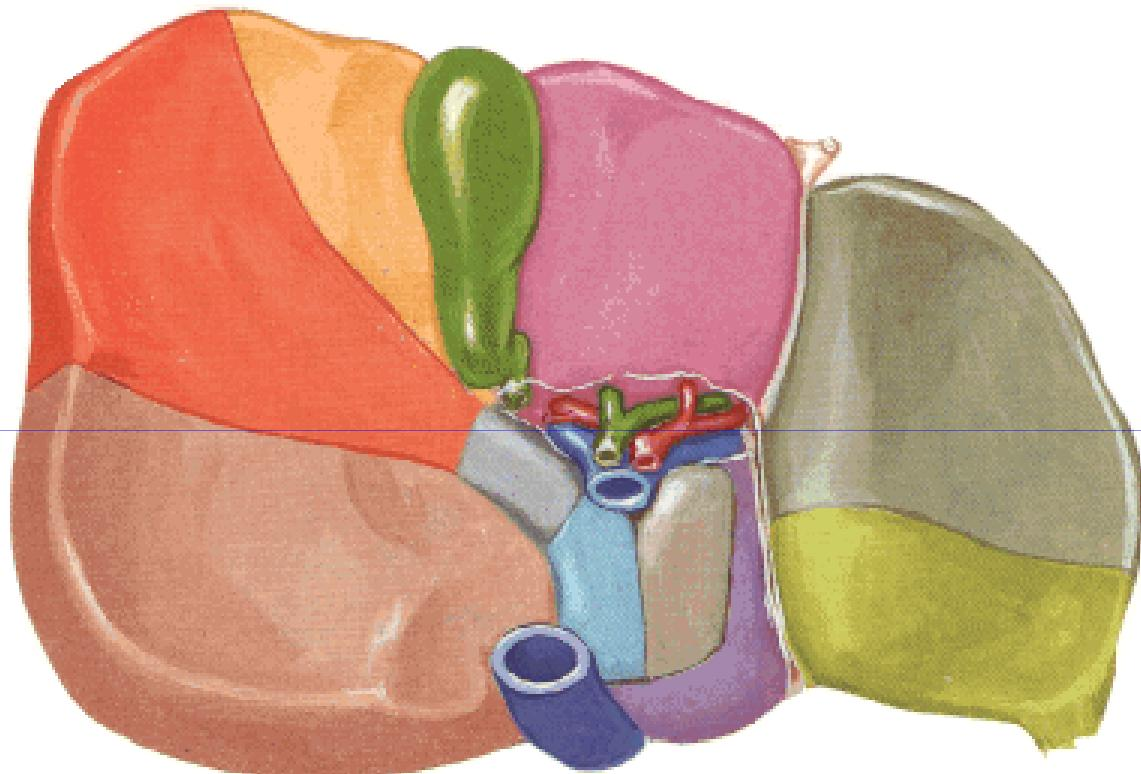

d'Netter
© CIBA-GEIGY





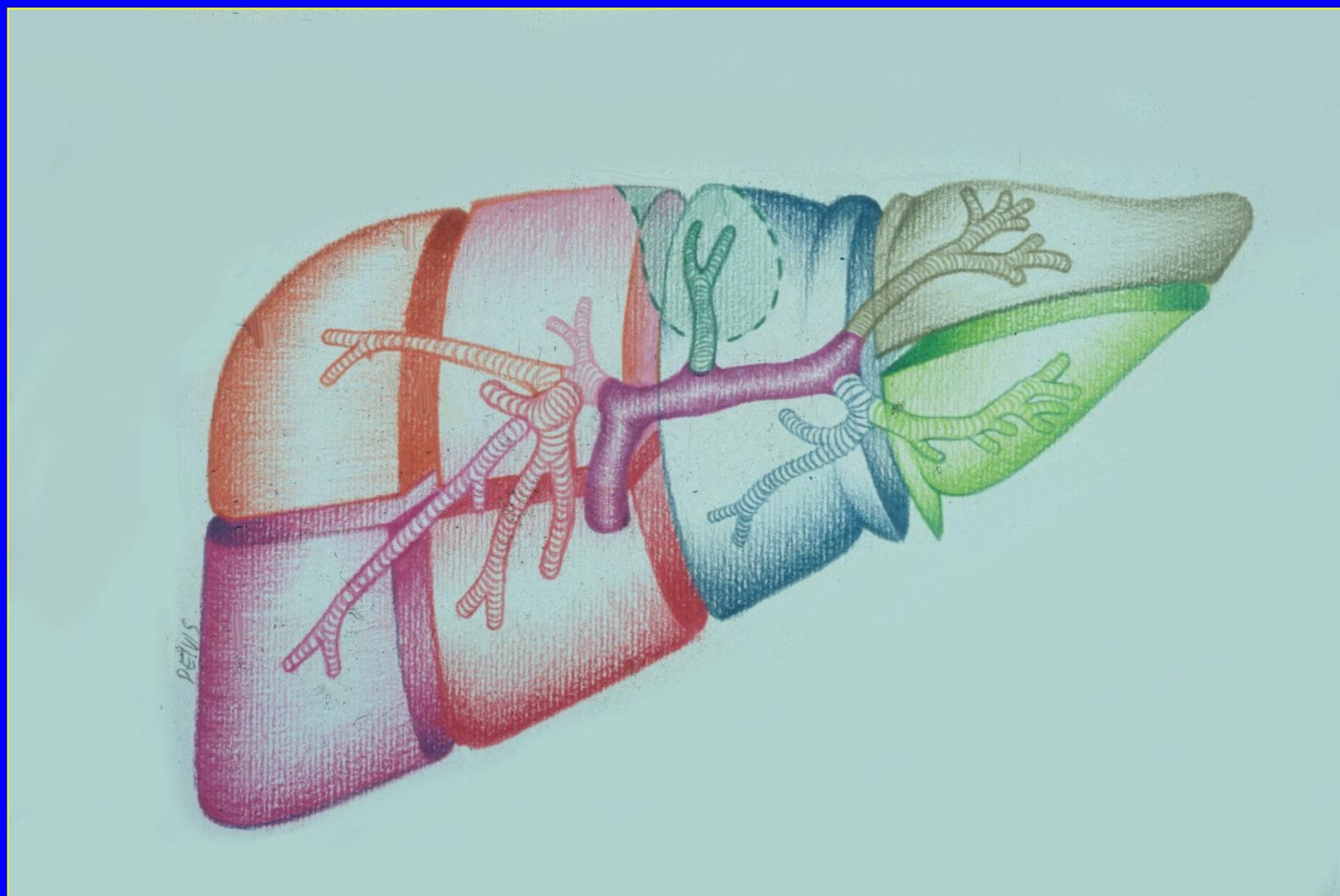

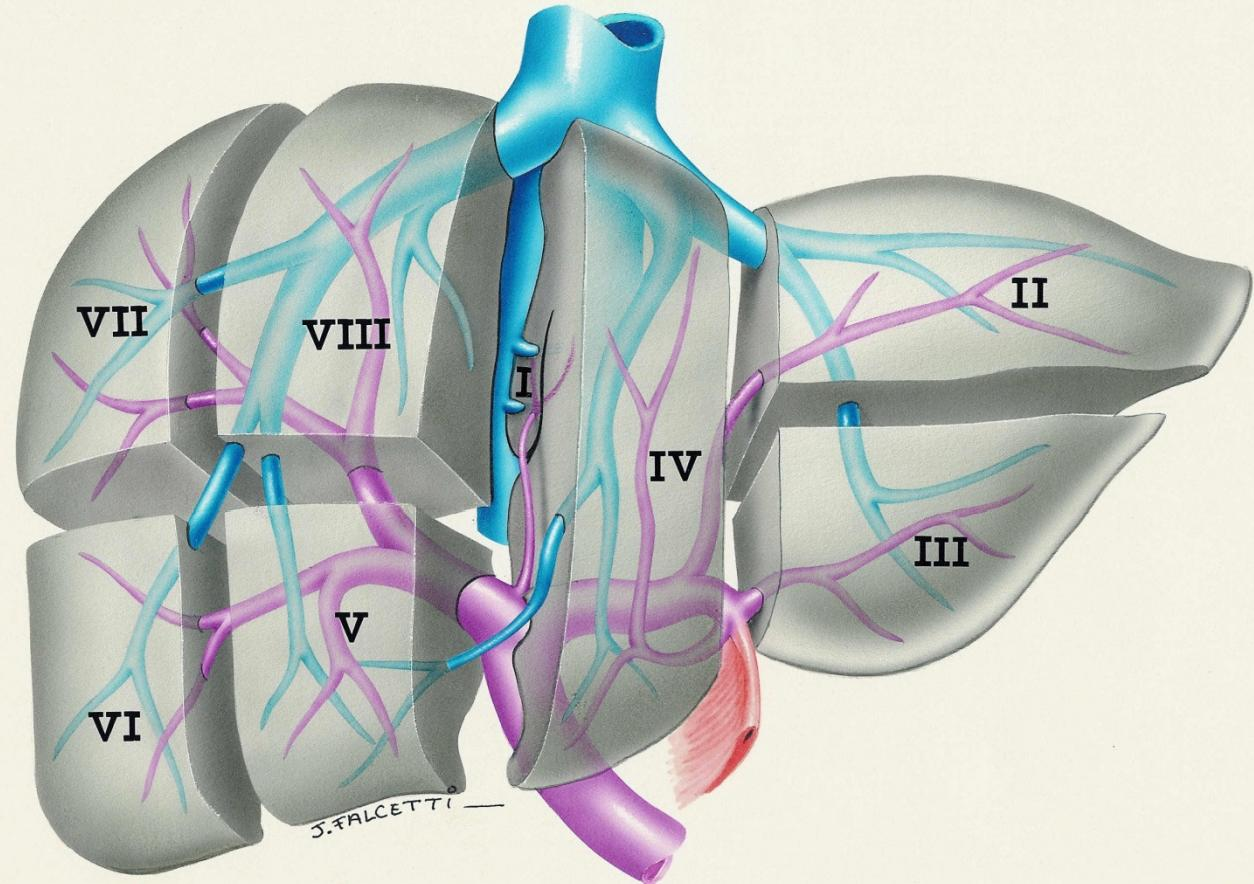

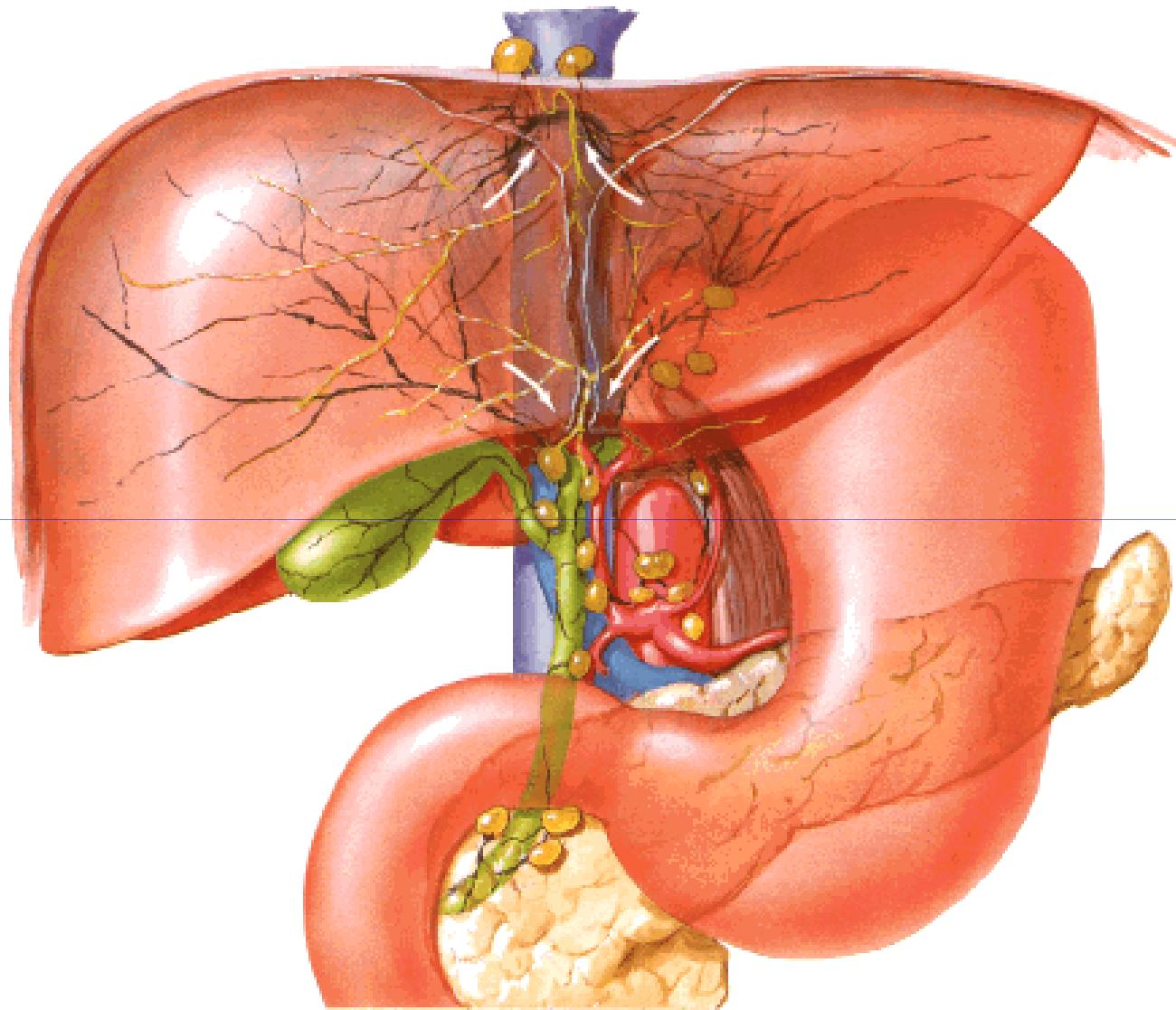

J. Nettler
© CIBA-GEIGY

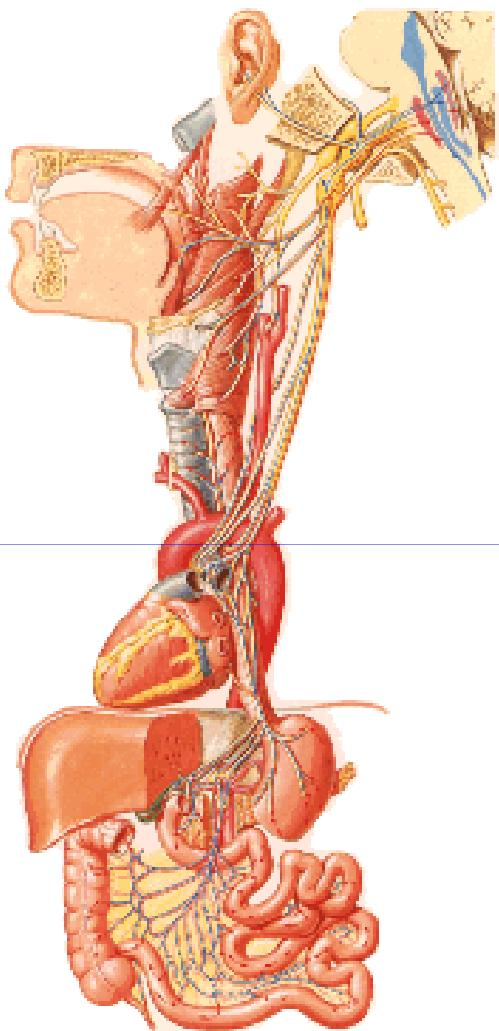

L. Nettekoven
© CIBA-GEIGY

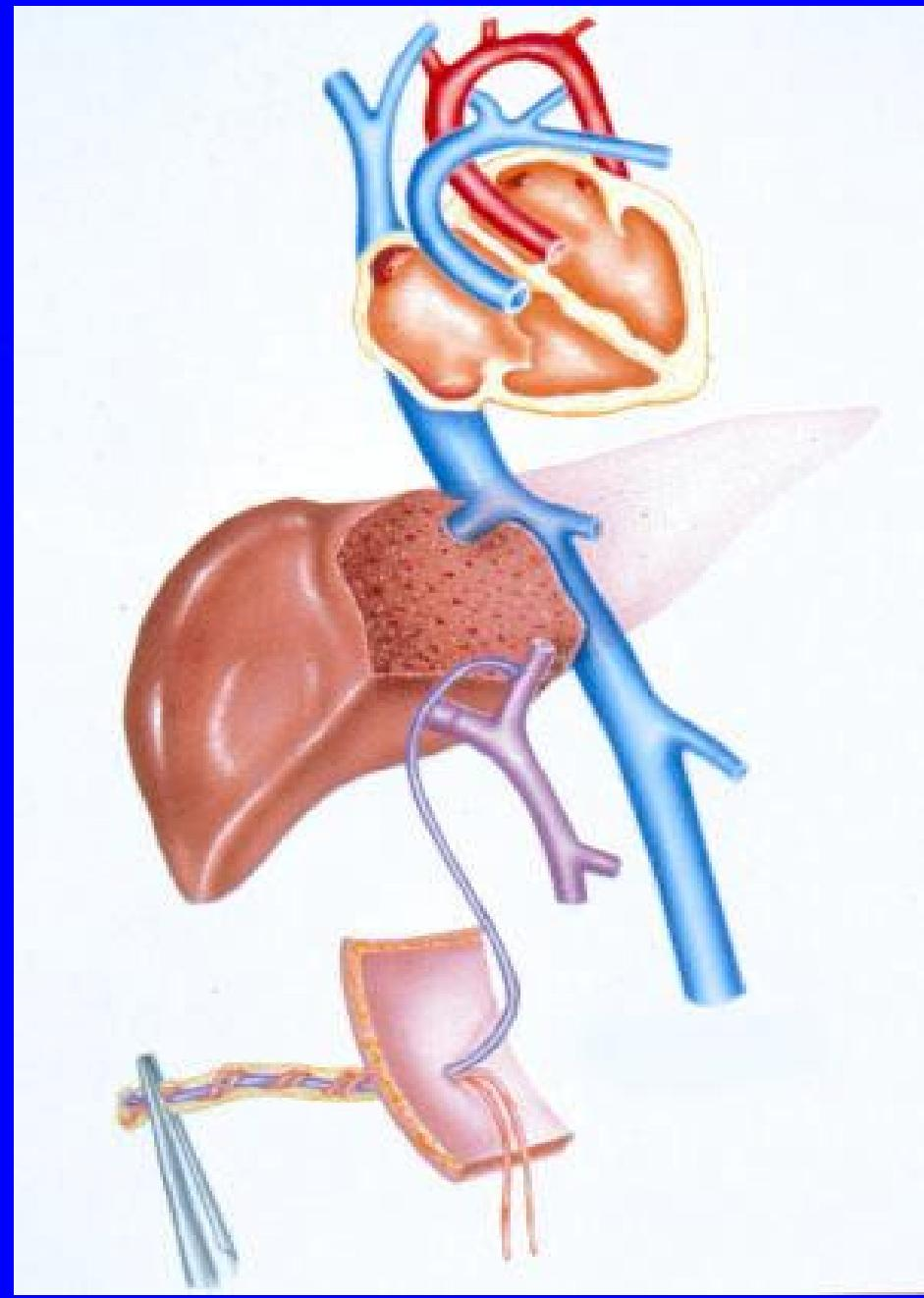

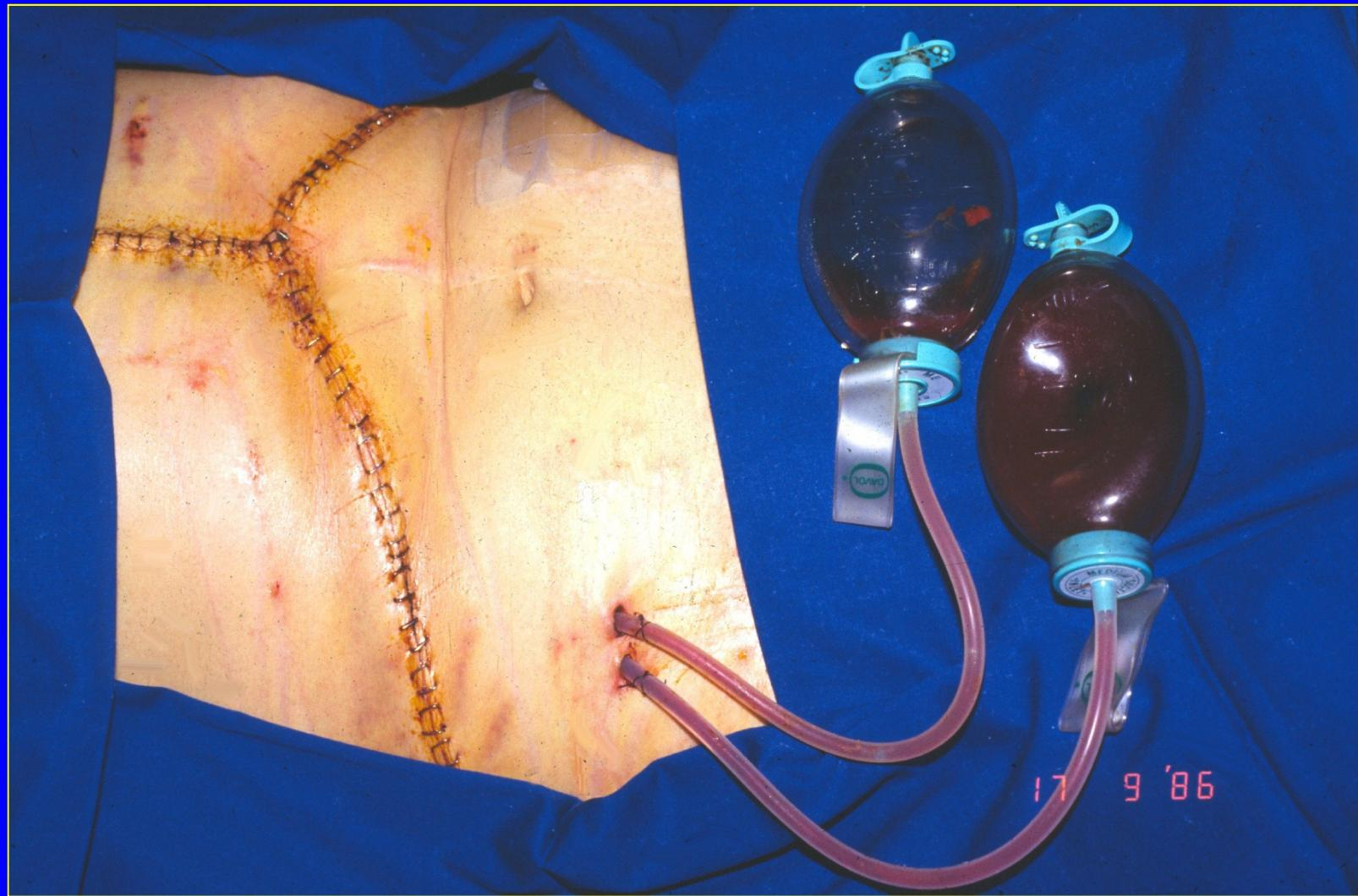

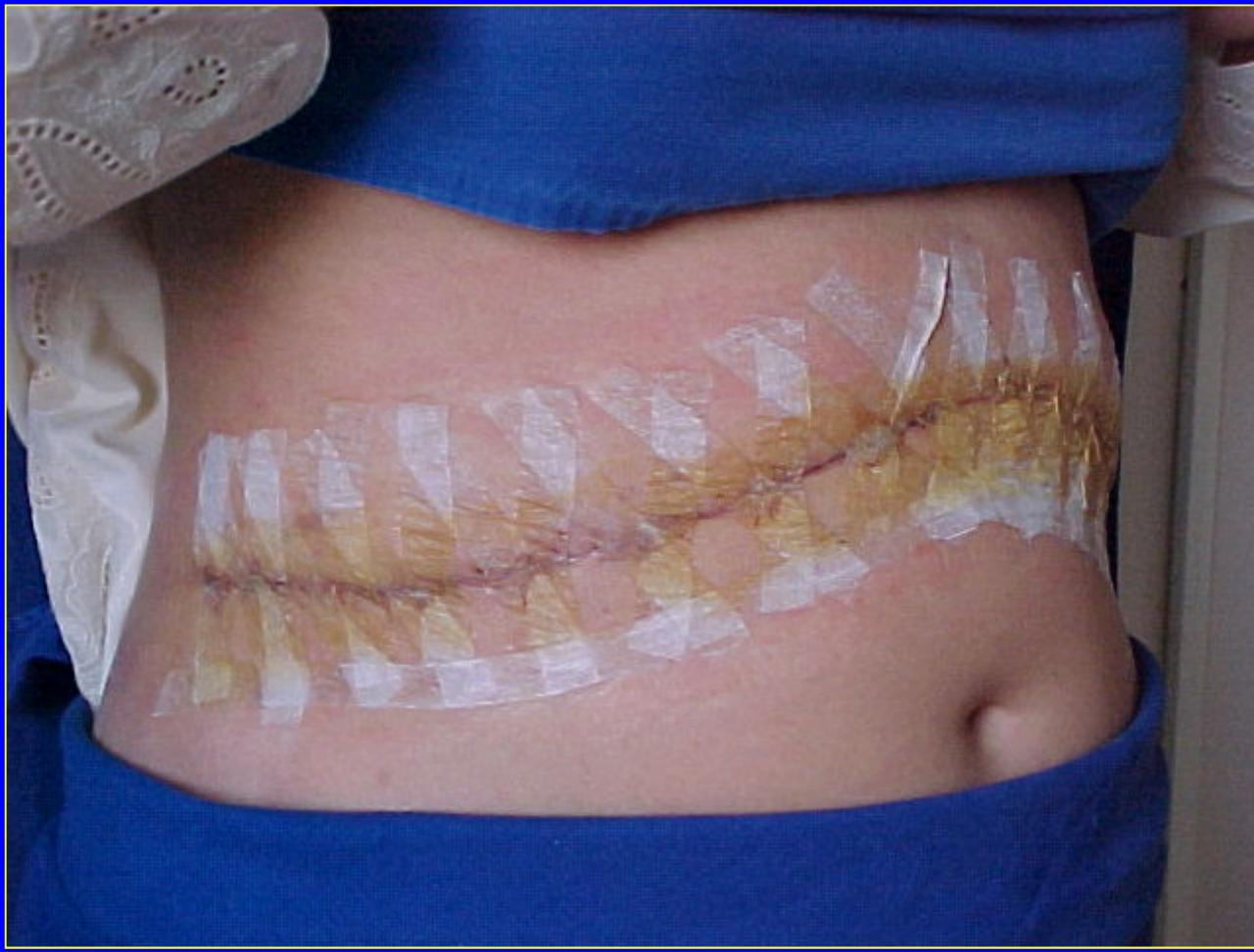

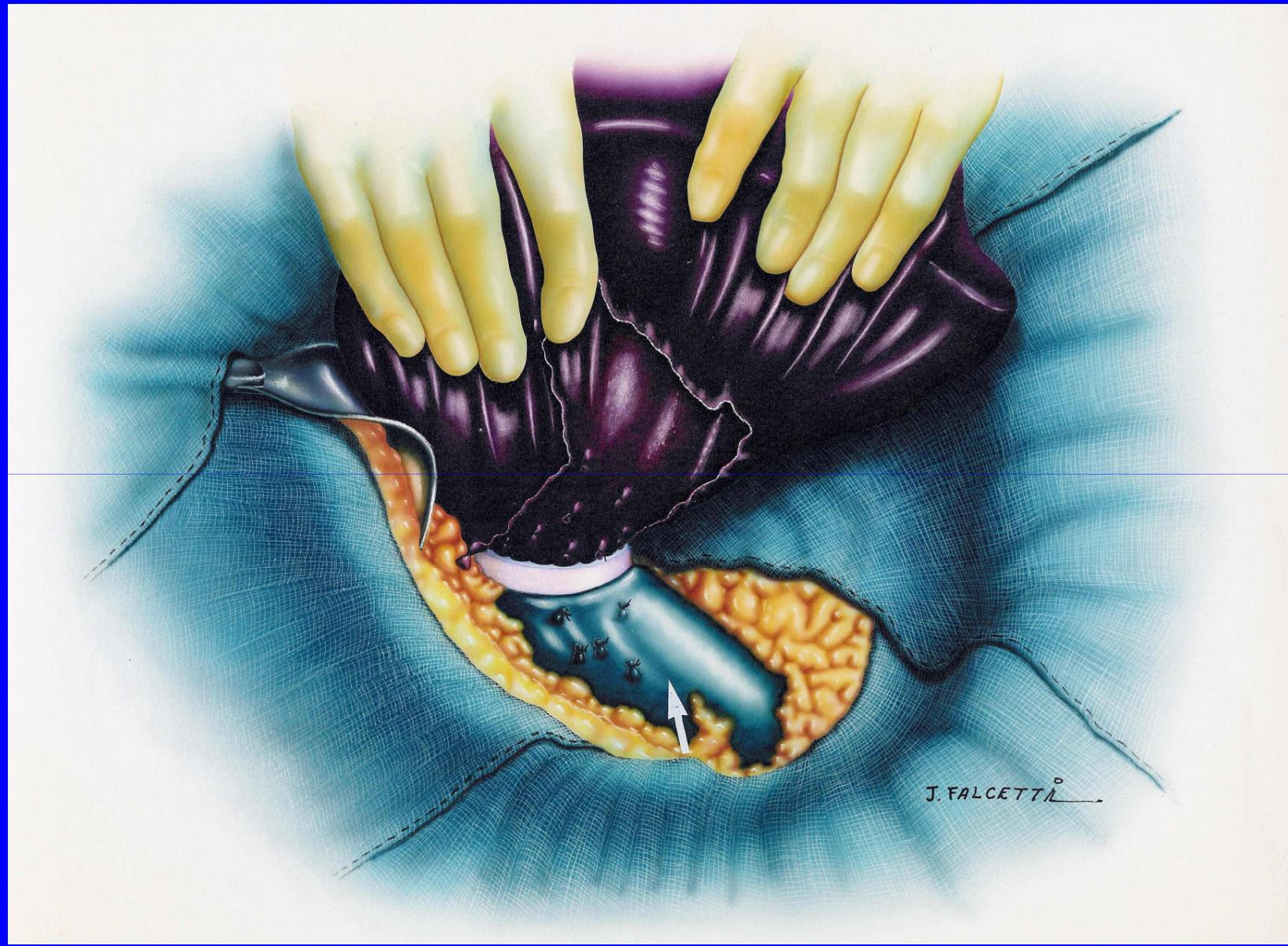

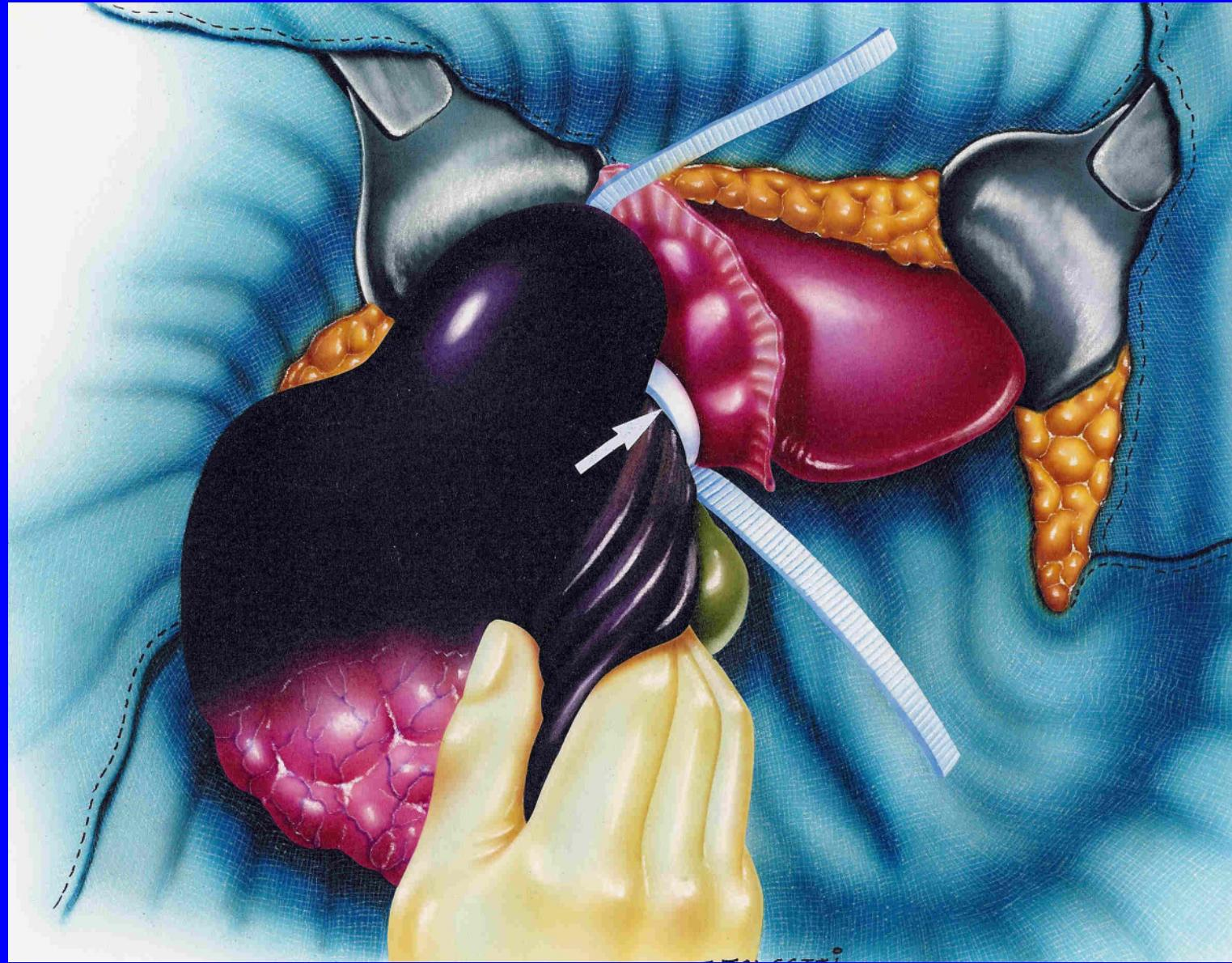

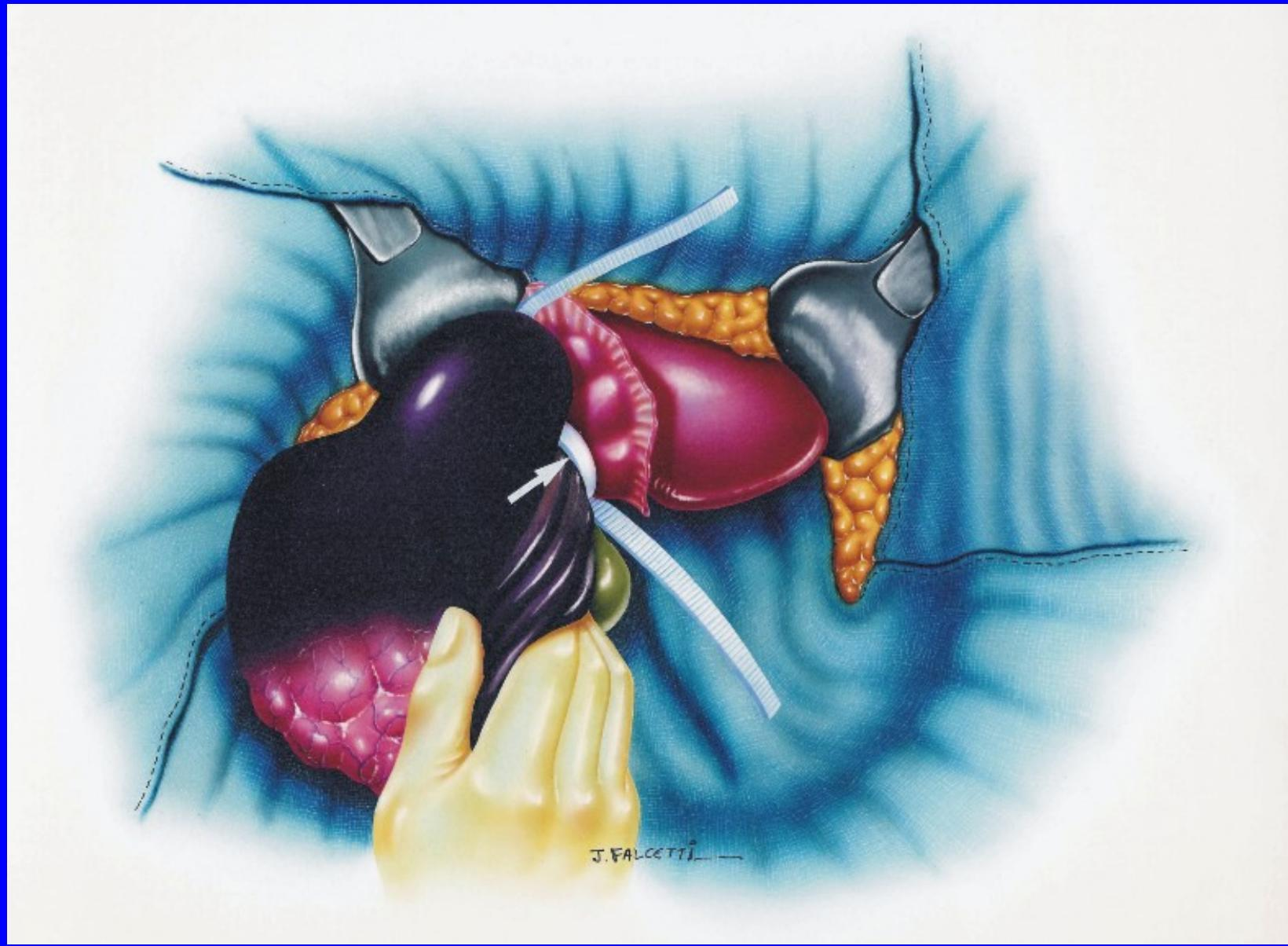

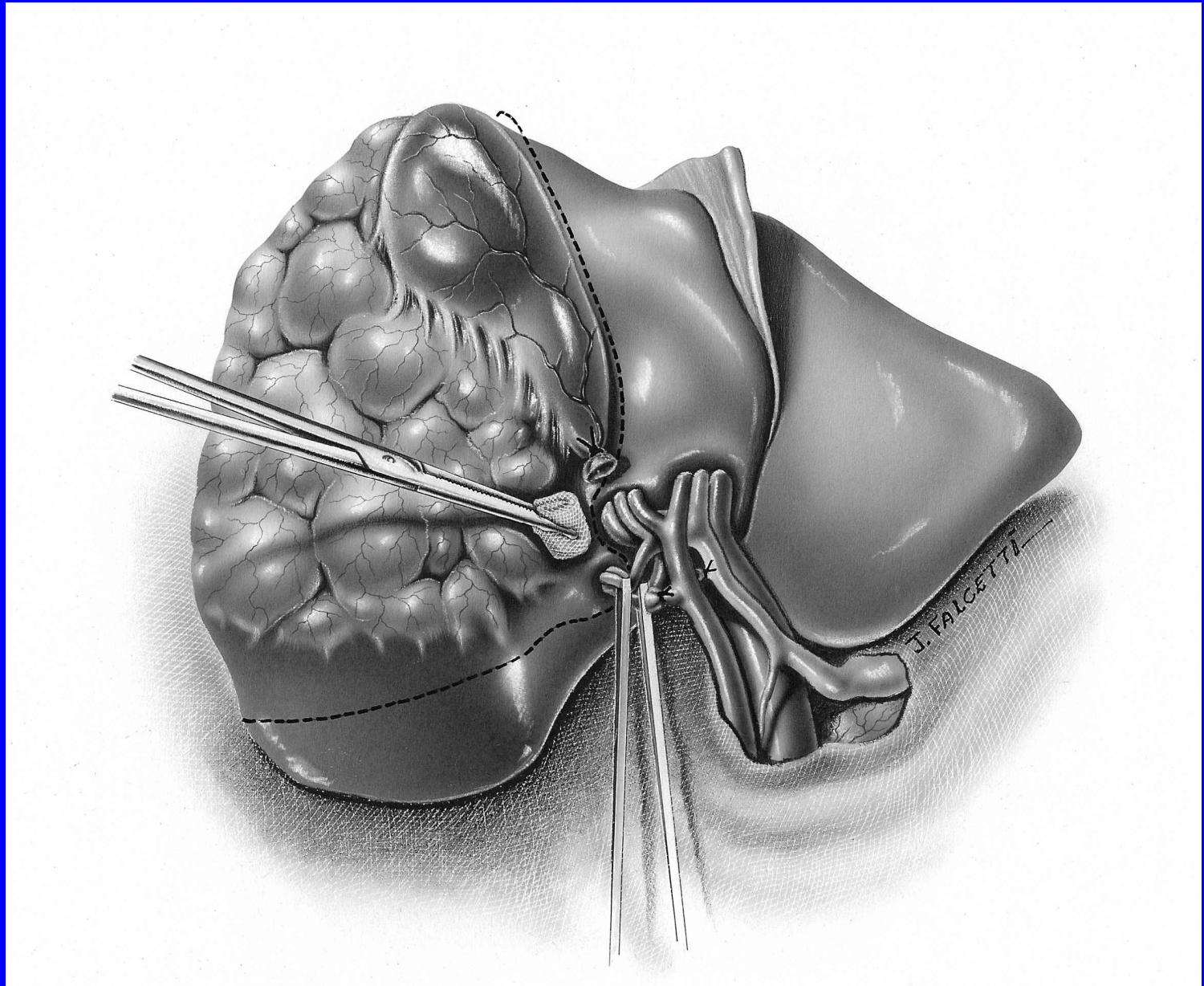

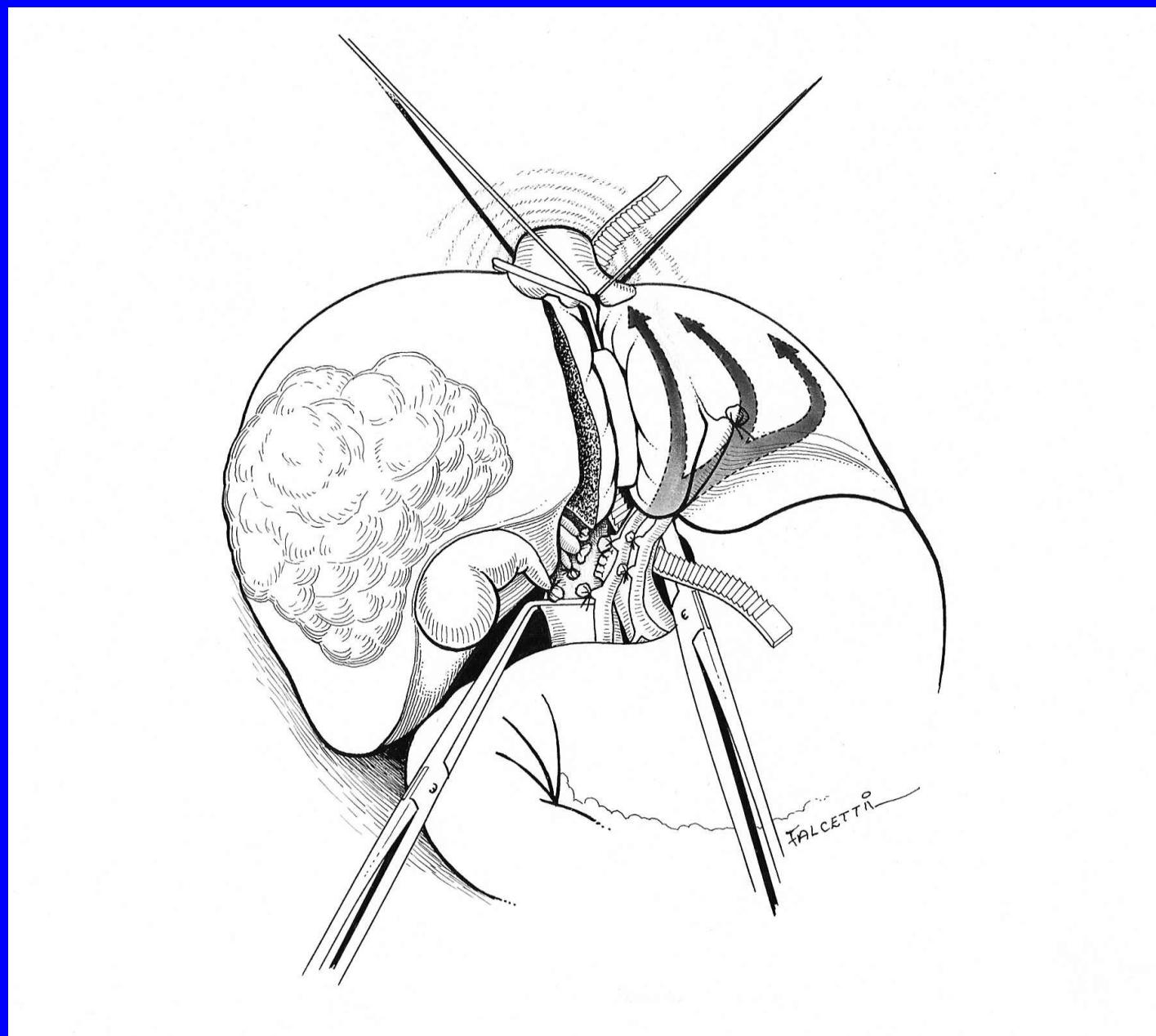

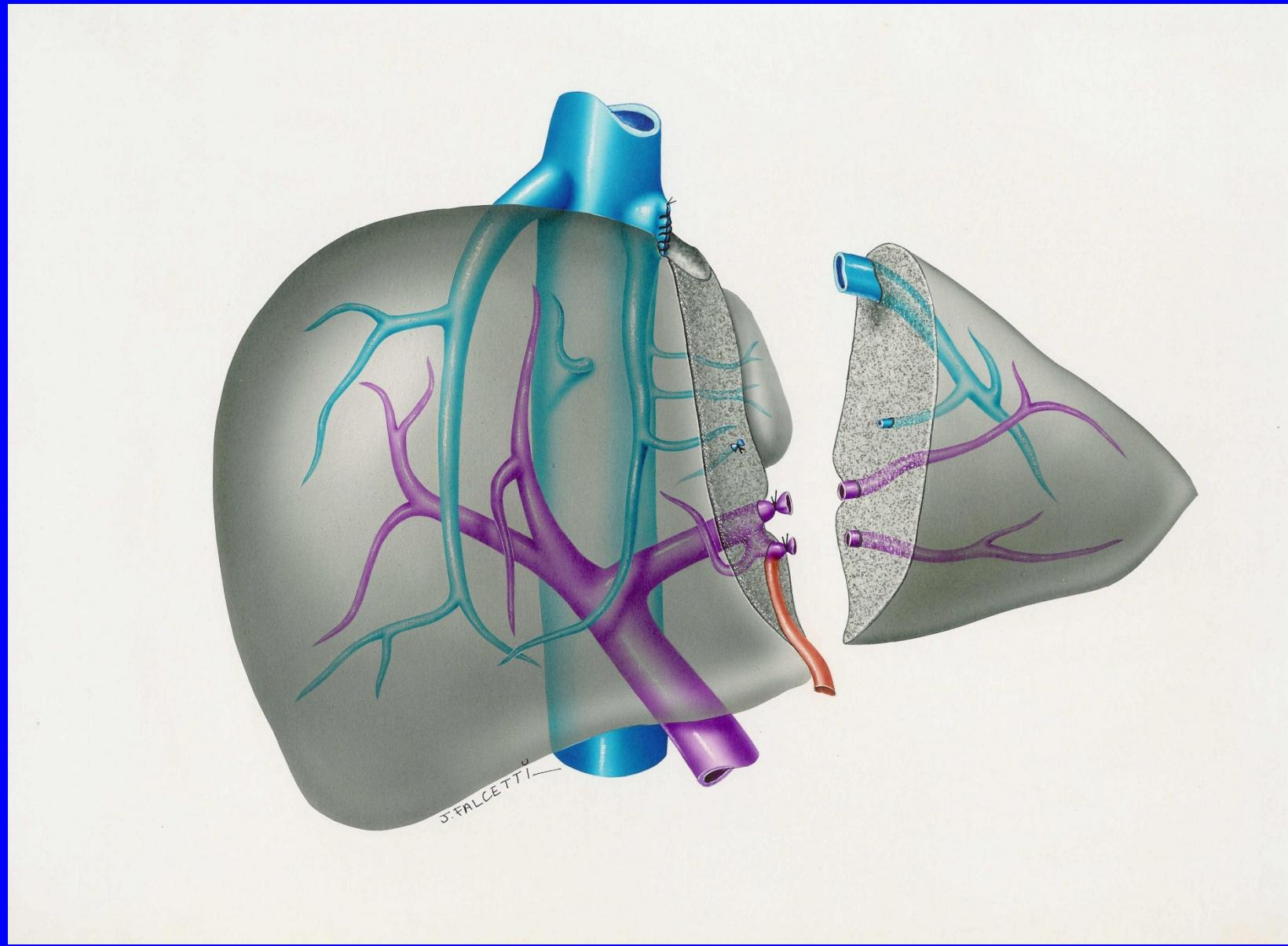

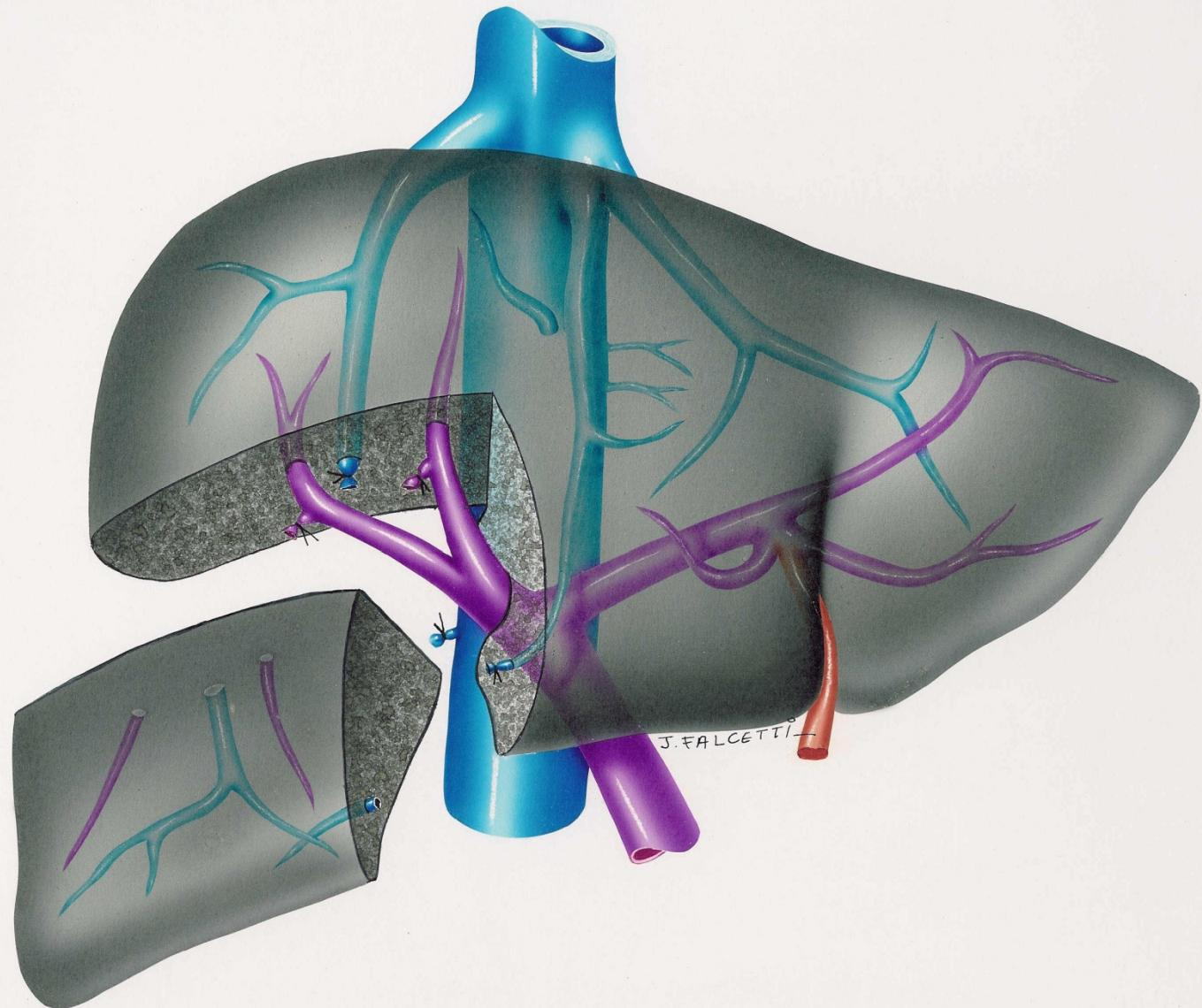

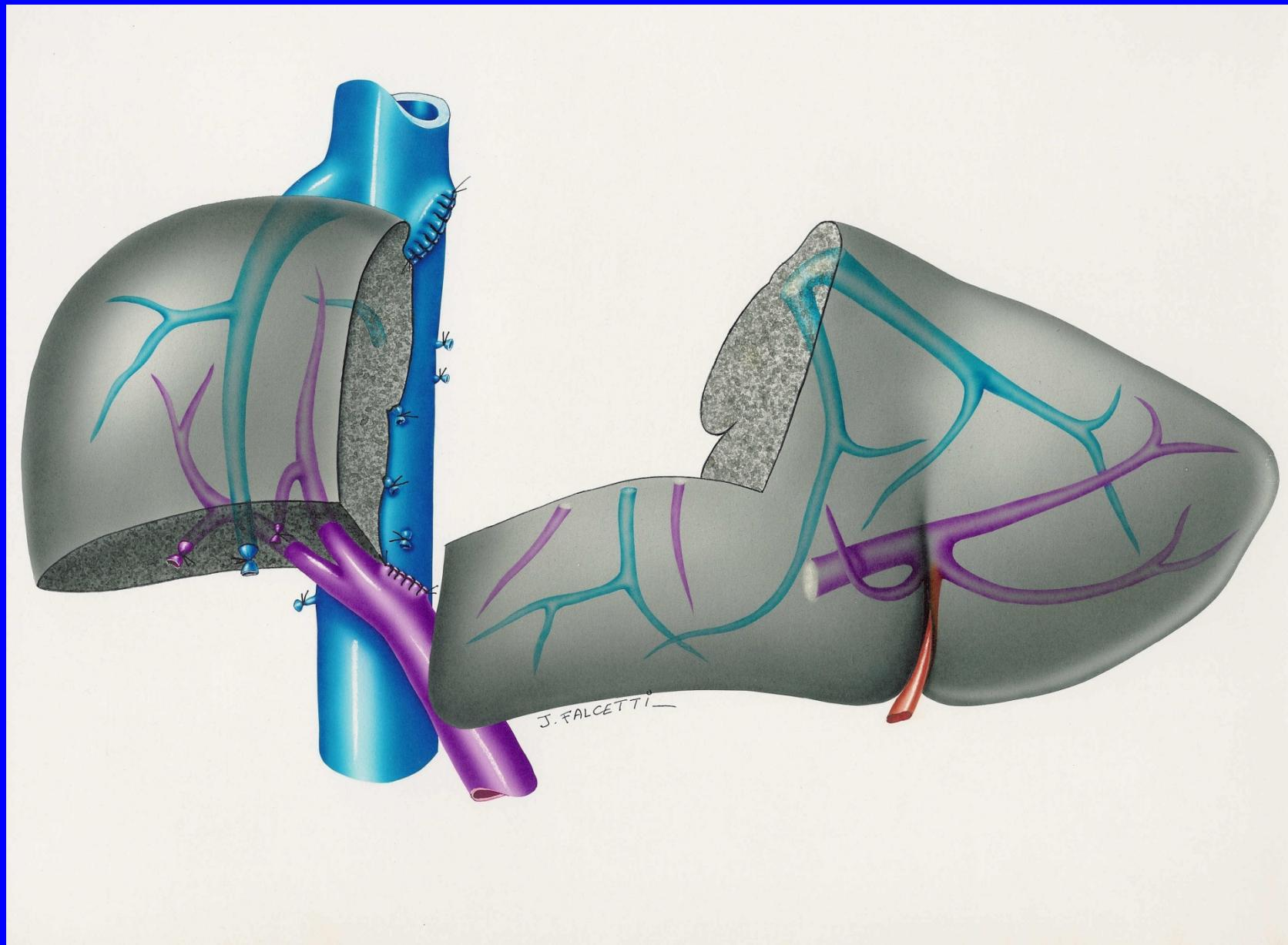

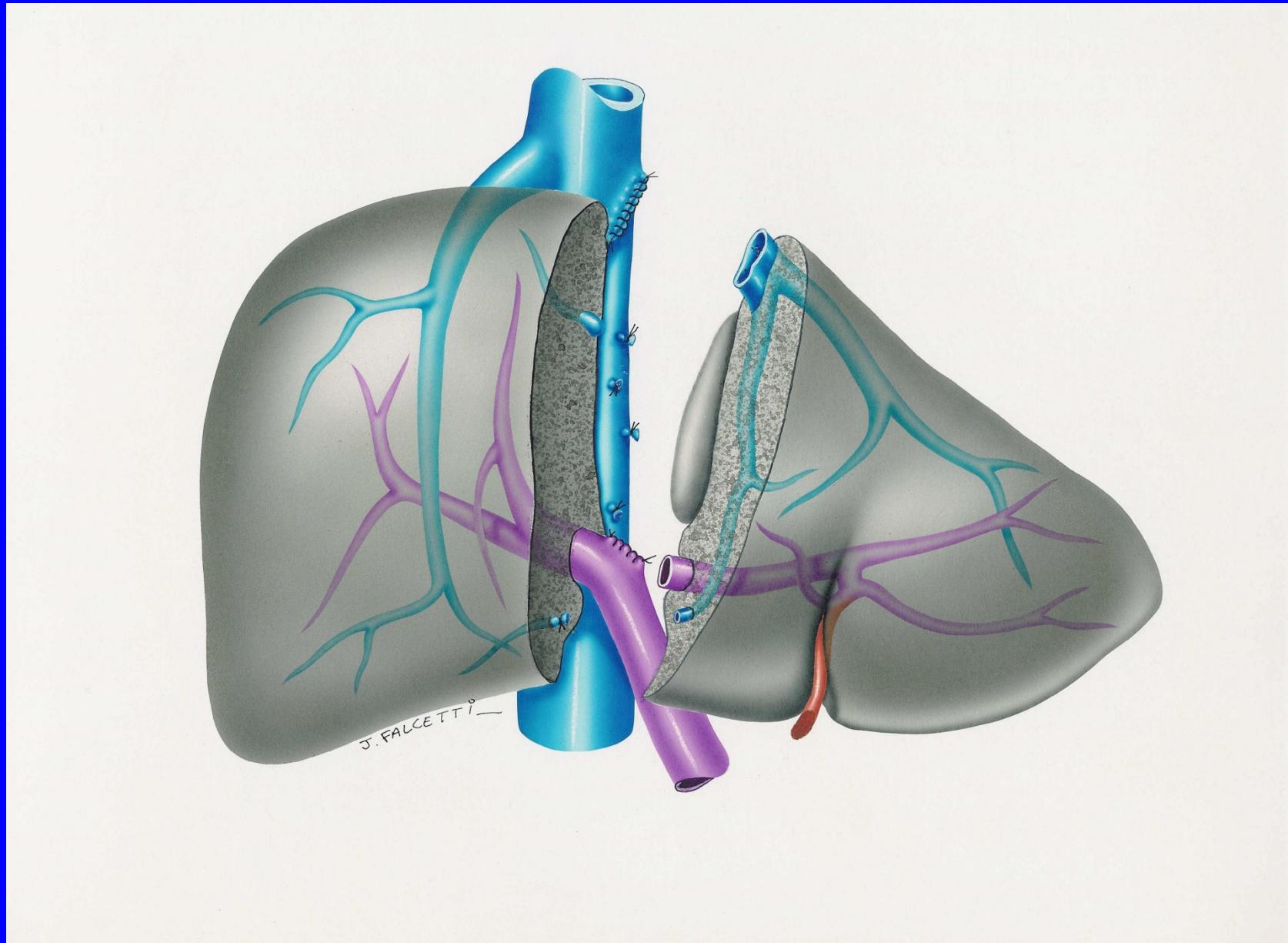

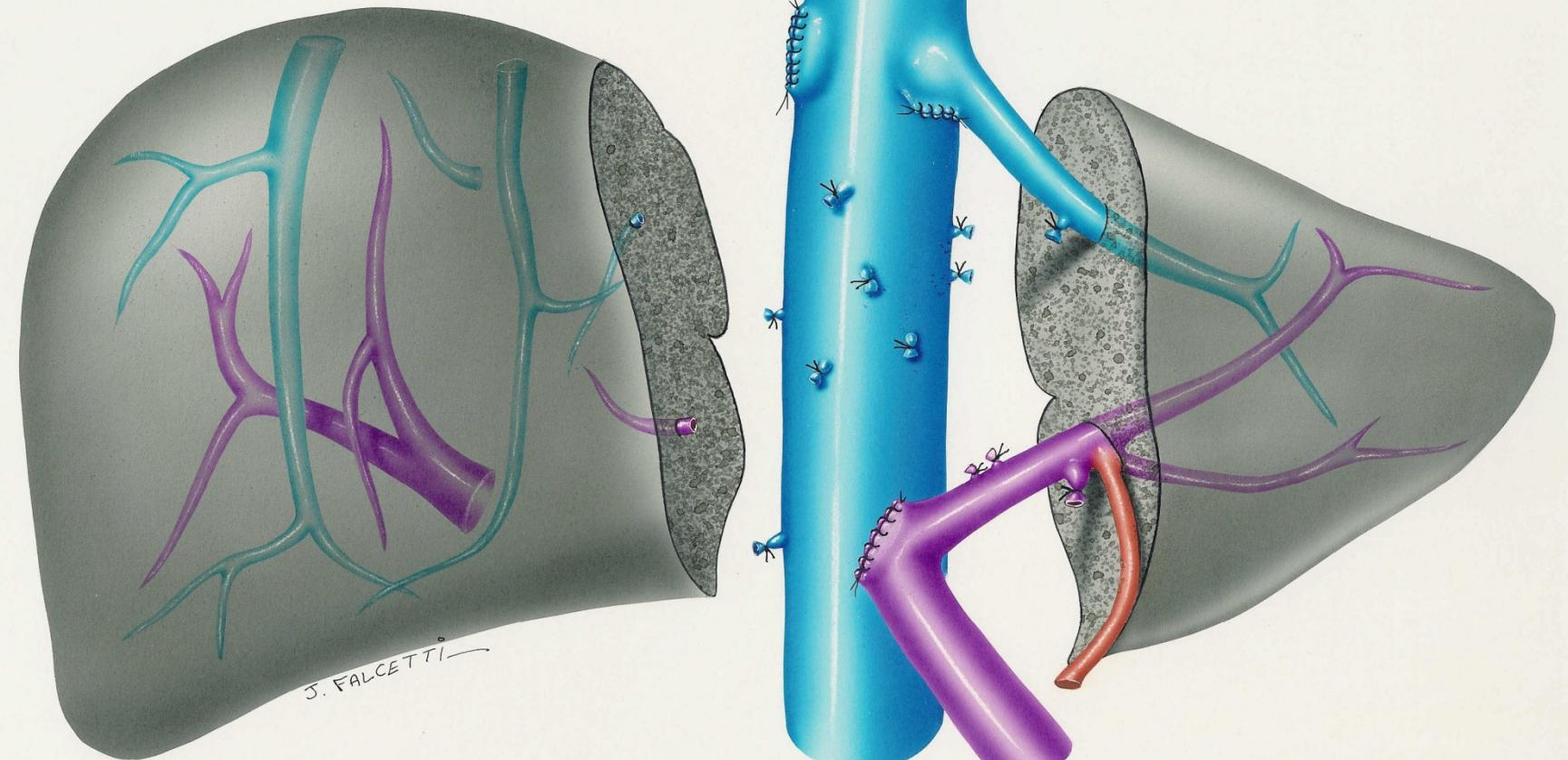

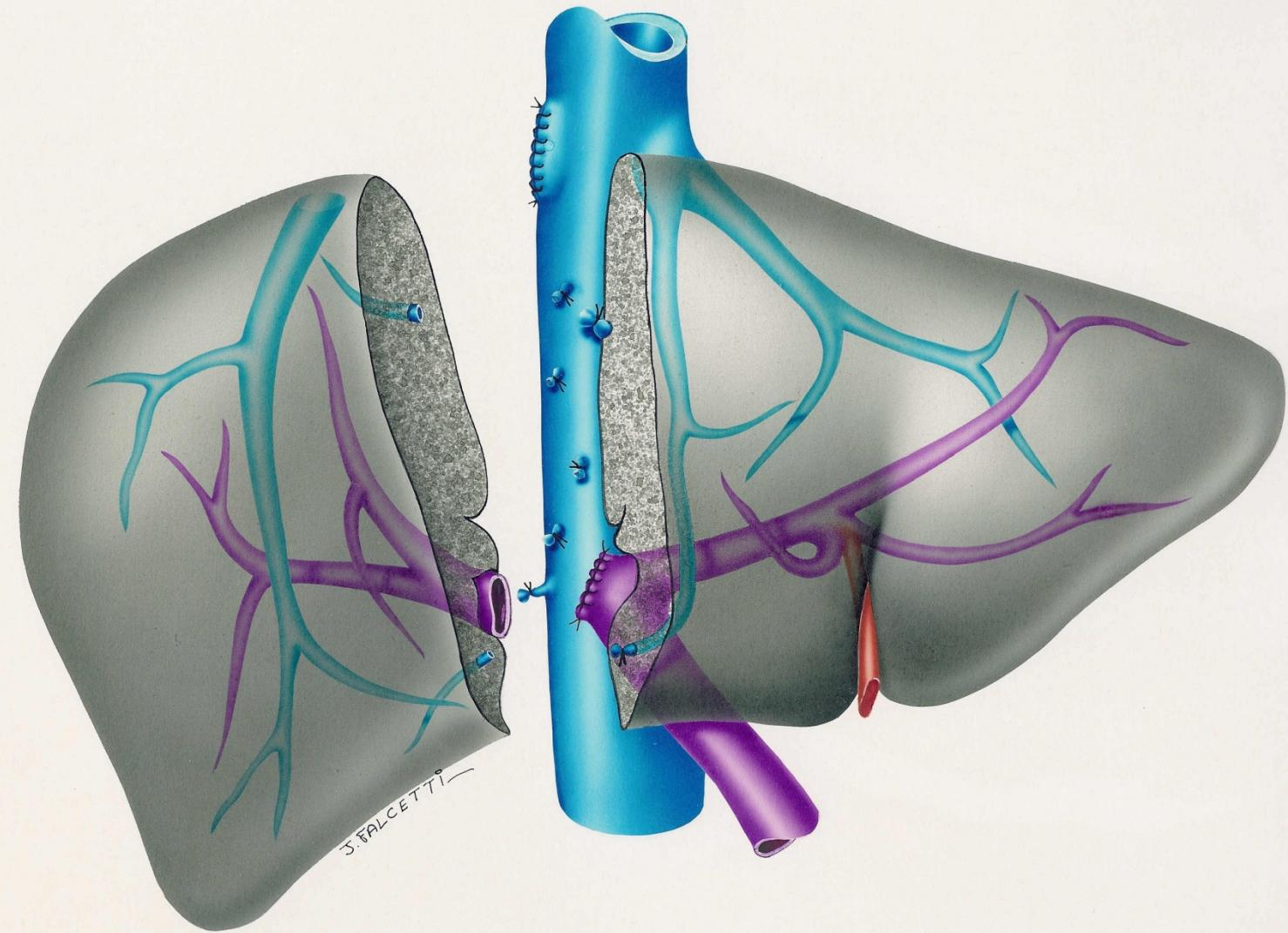

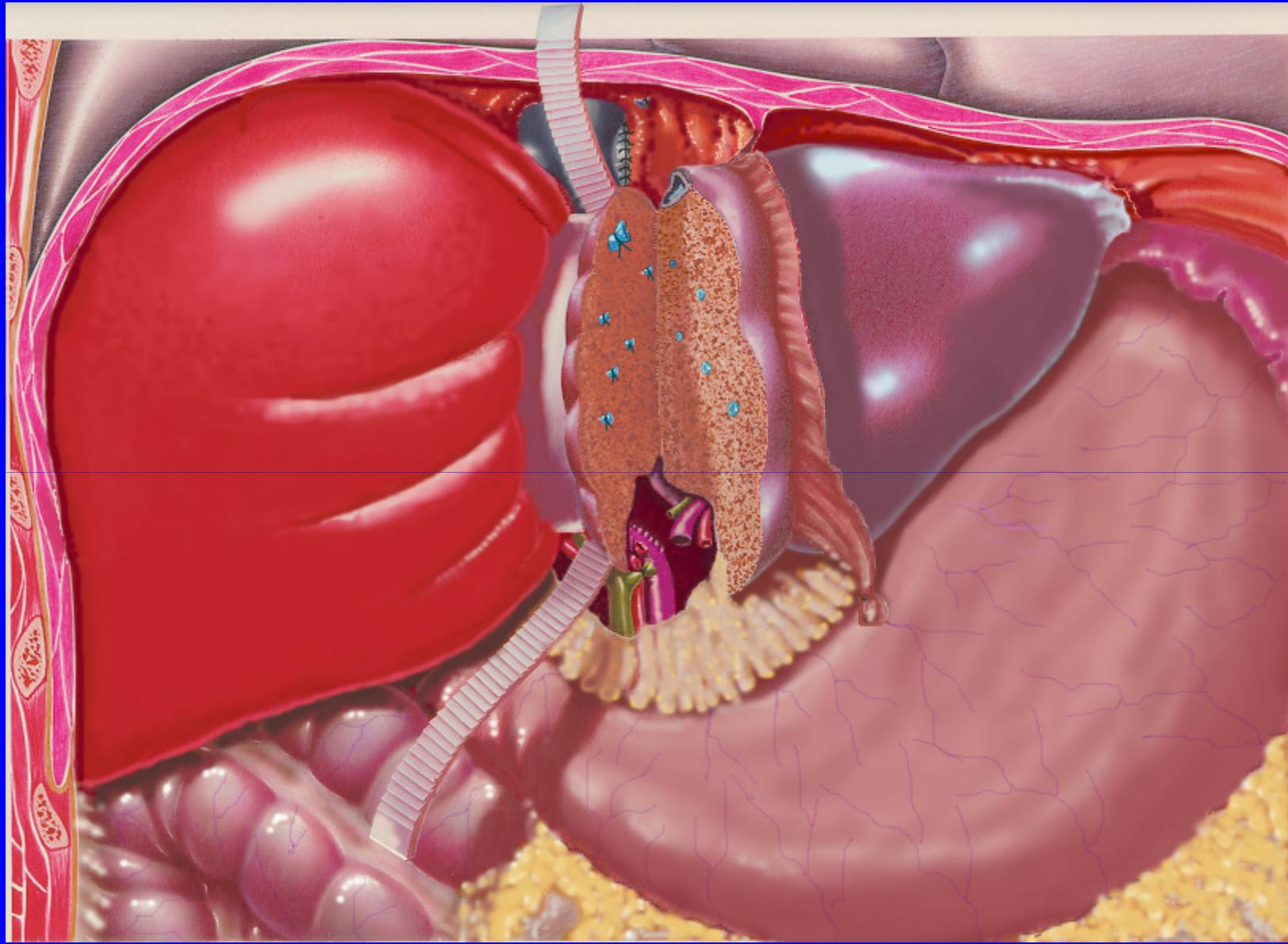

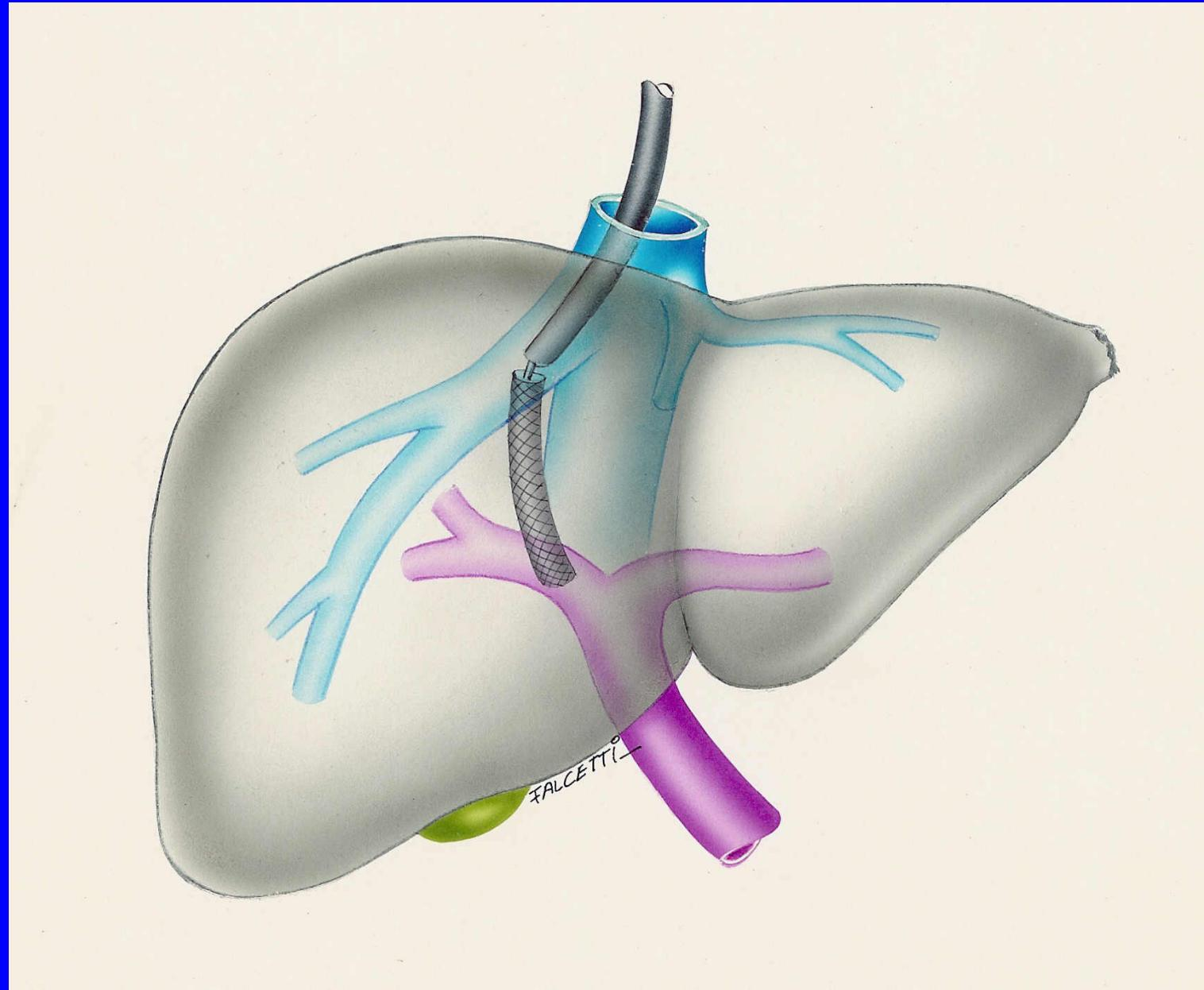

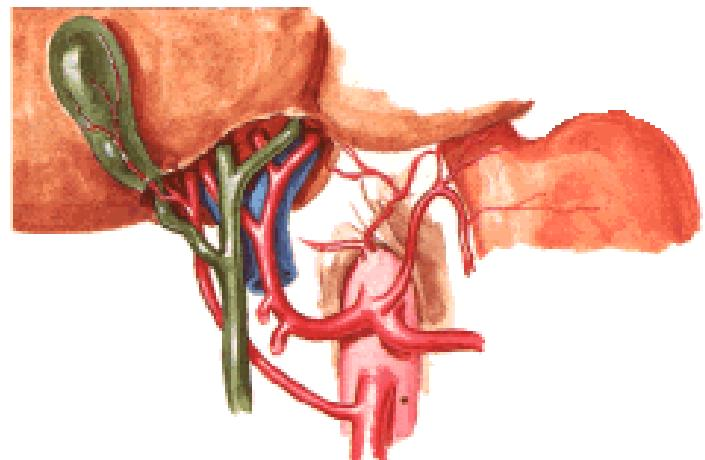

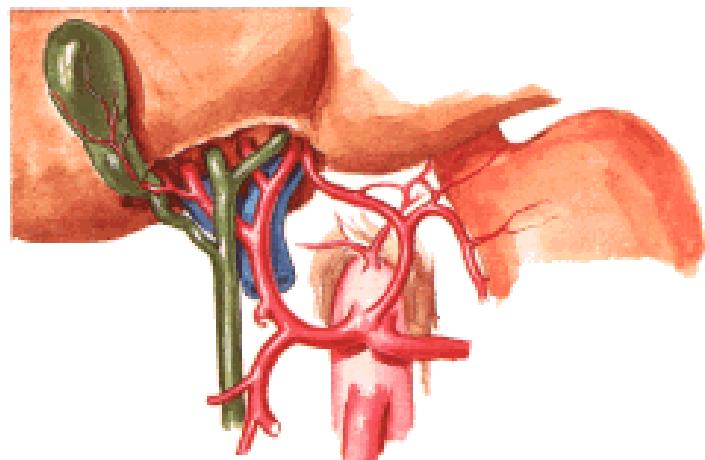

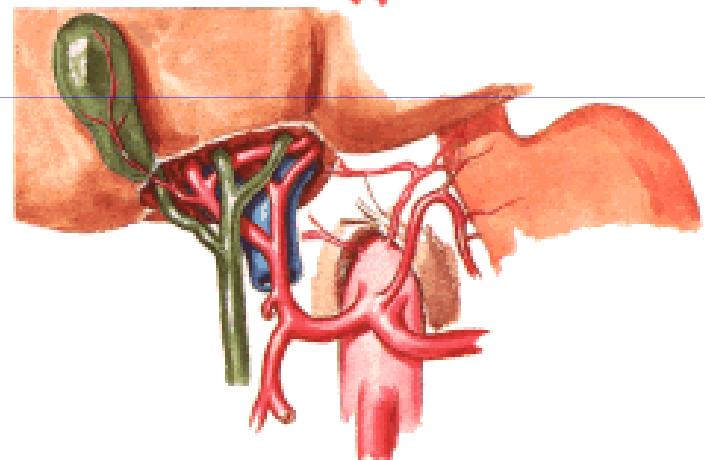

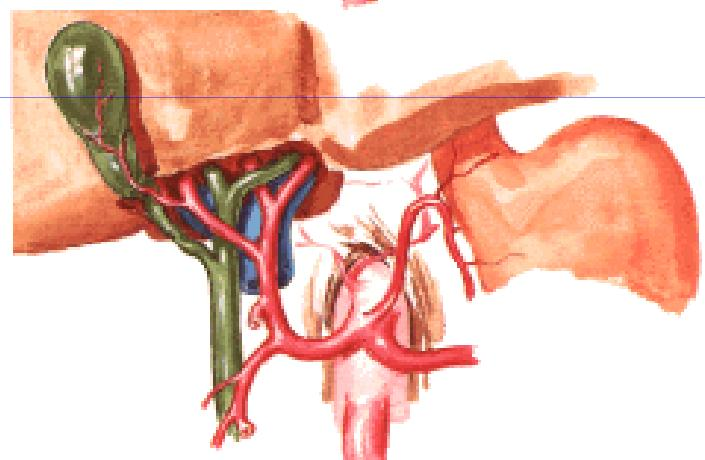

J. Nettekoven
© CIBA-GEIGY





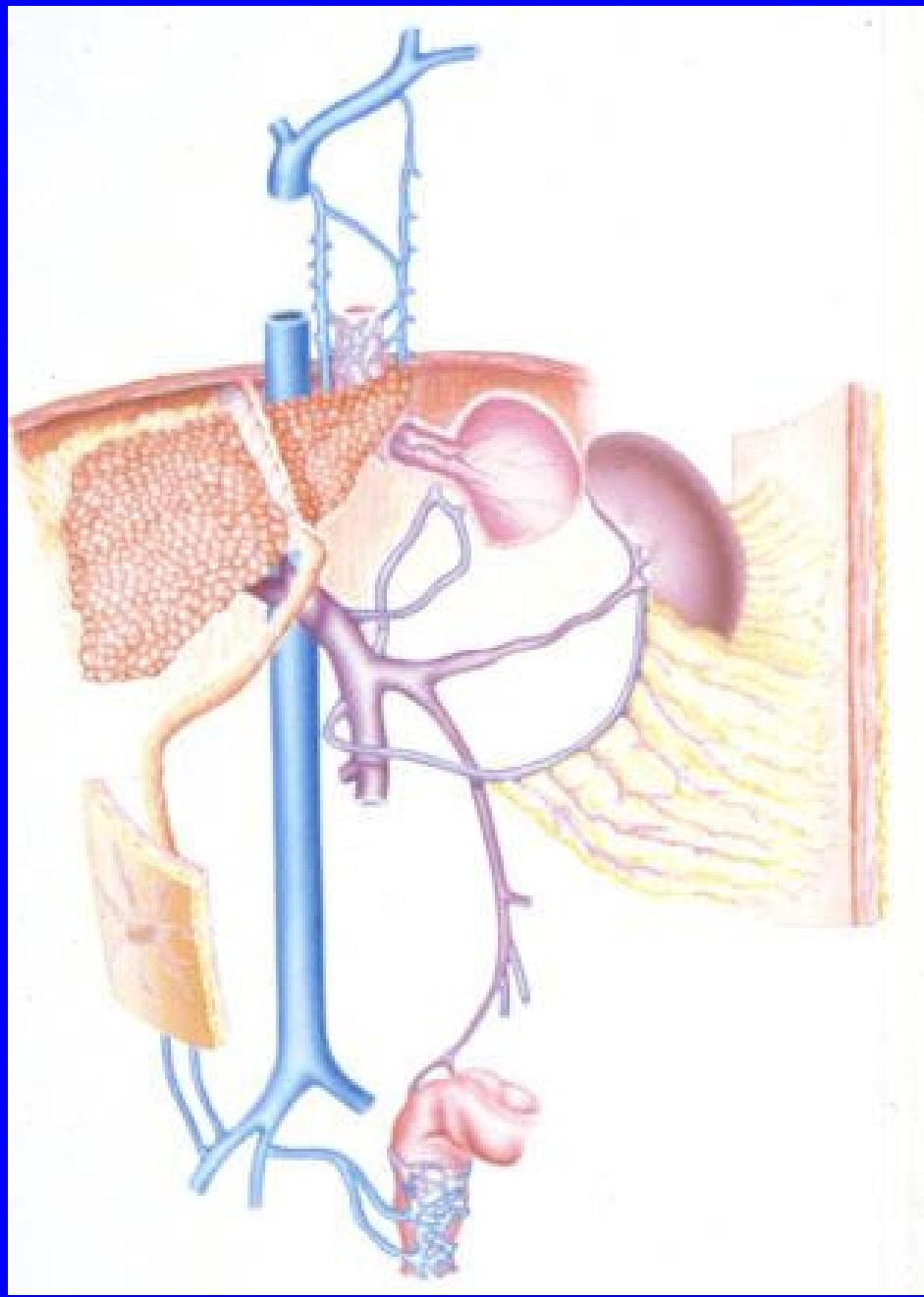

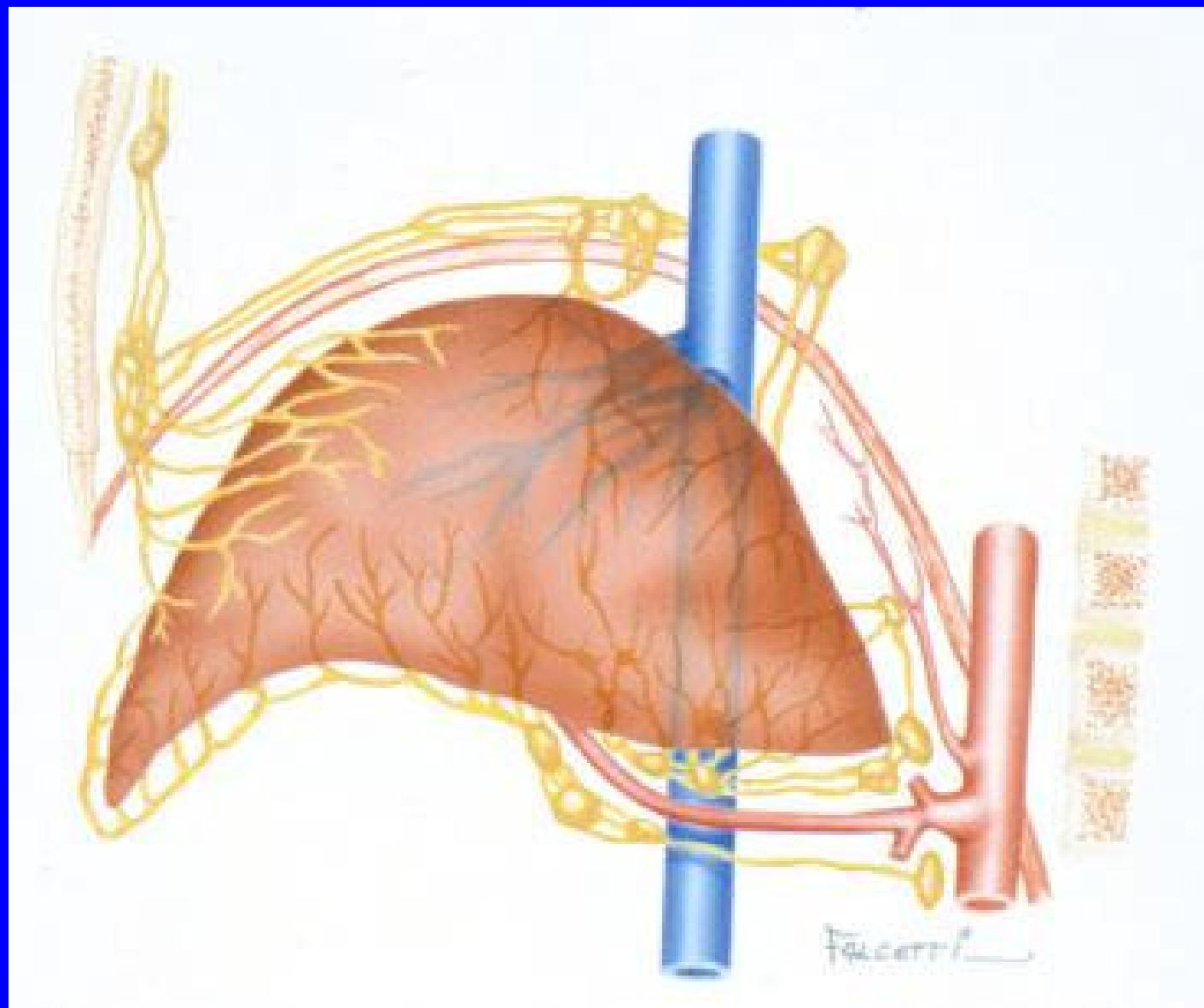

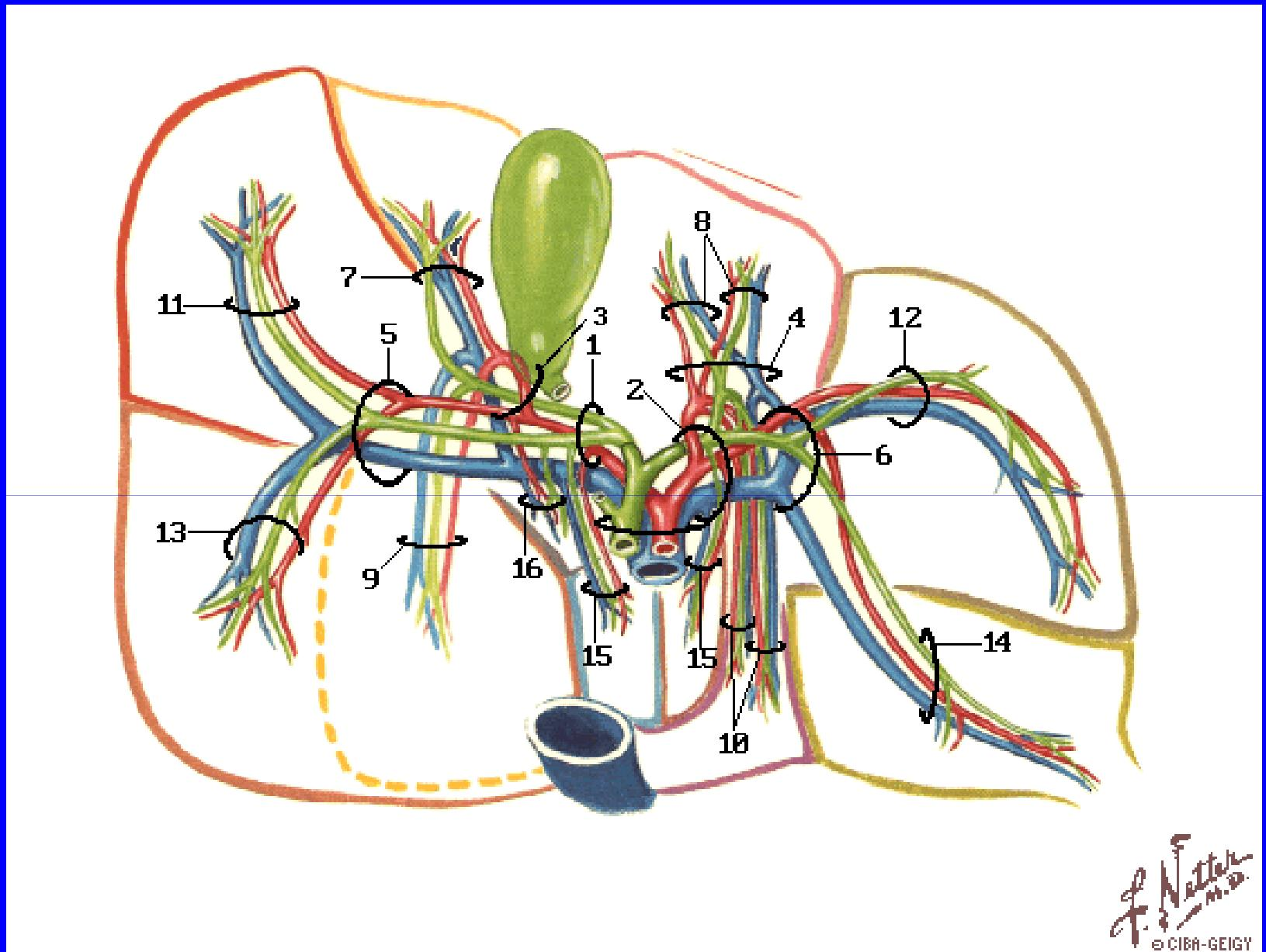

F. Netter M.D.
© CIBA-GEIGY

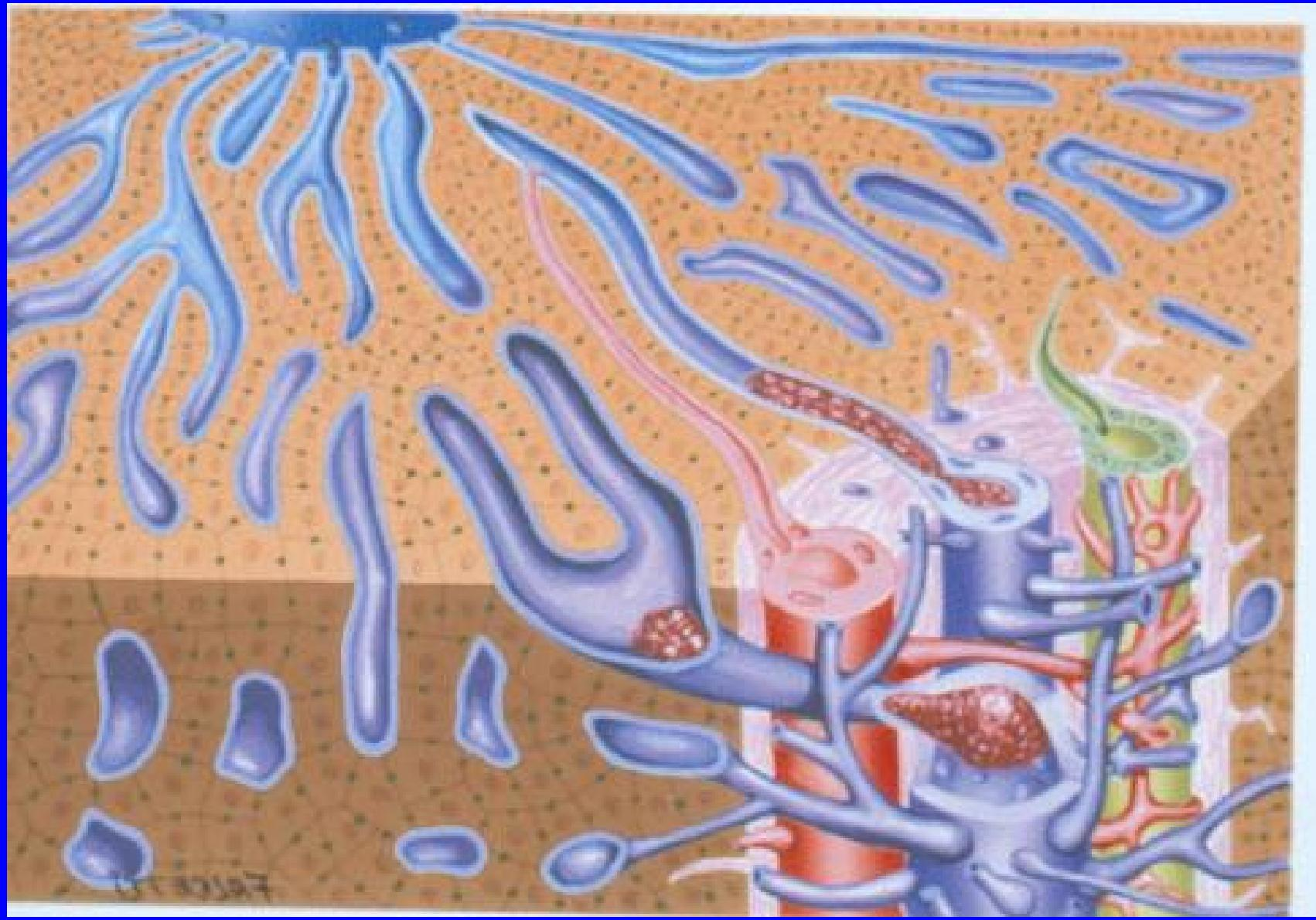

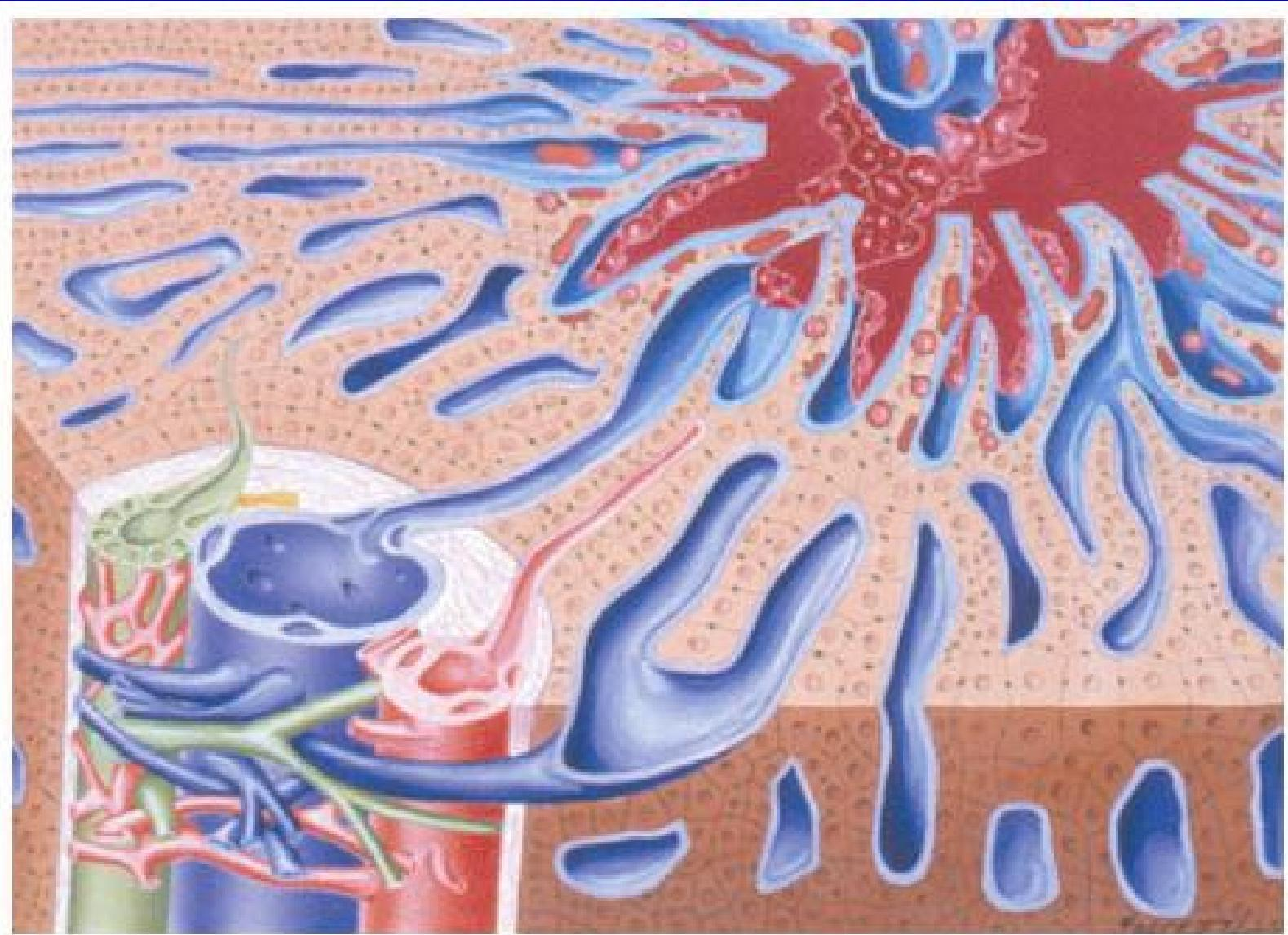

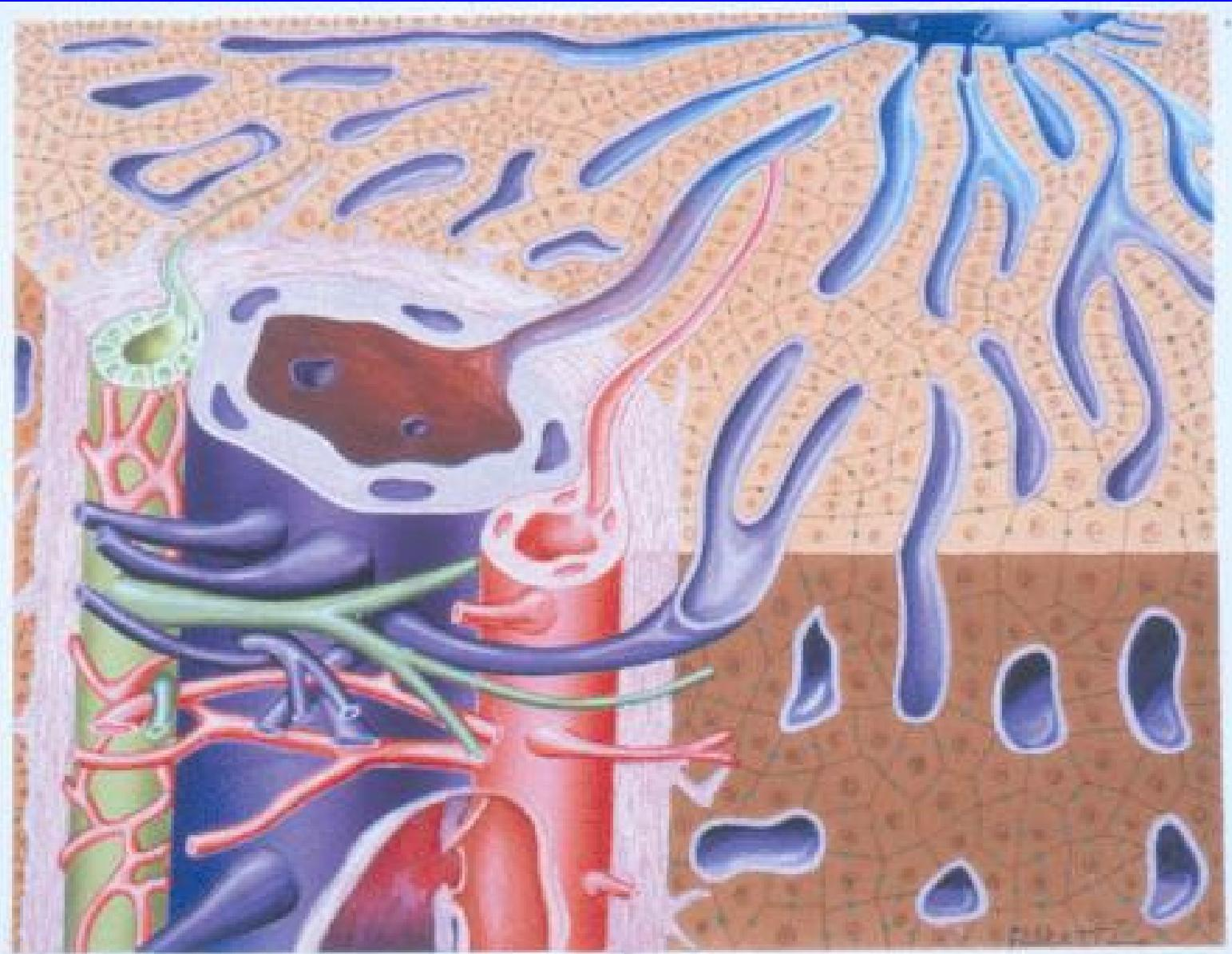

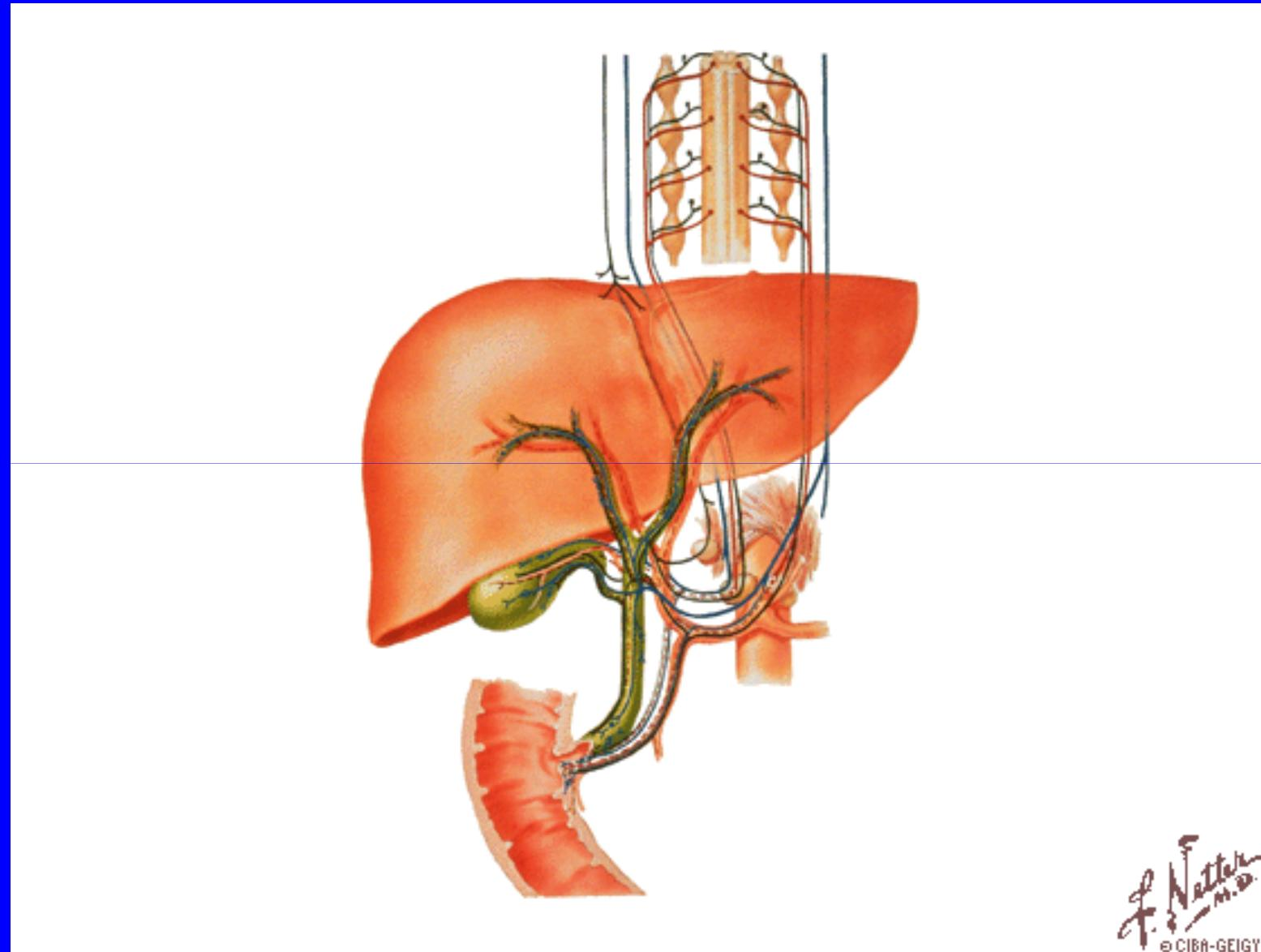

F. Netter M.D.
© CIBA-GEIGY



F. Netter
M.D.
© CIBA-GEIGY



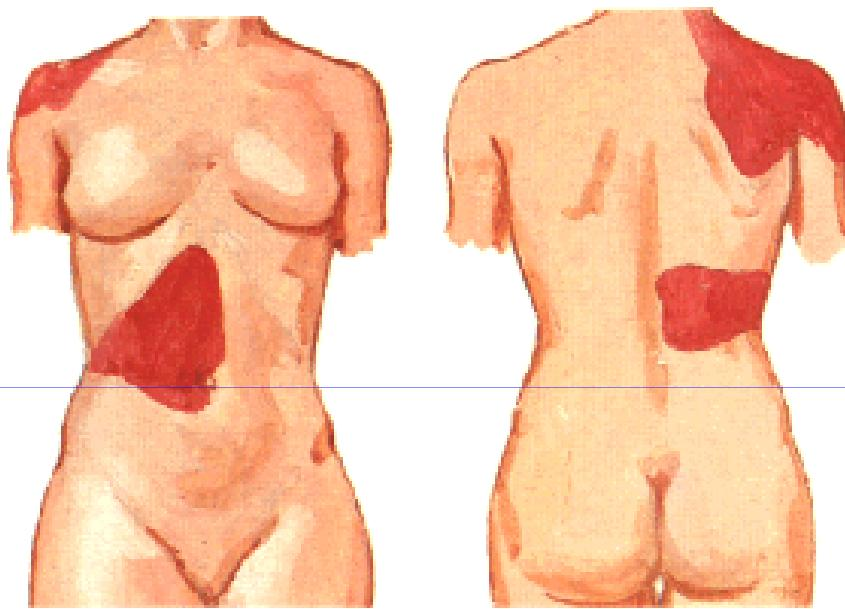

J. Nettler
© CIBA-GEIGY



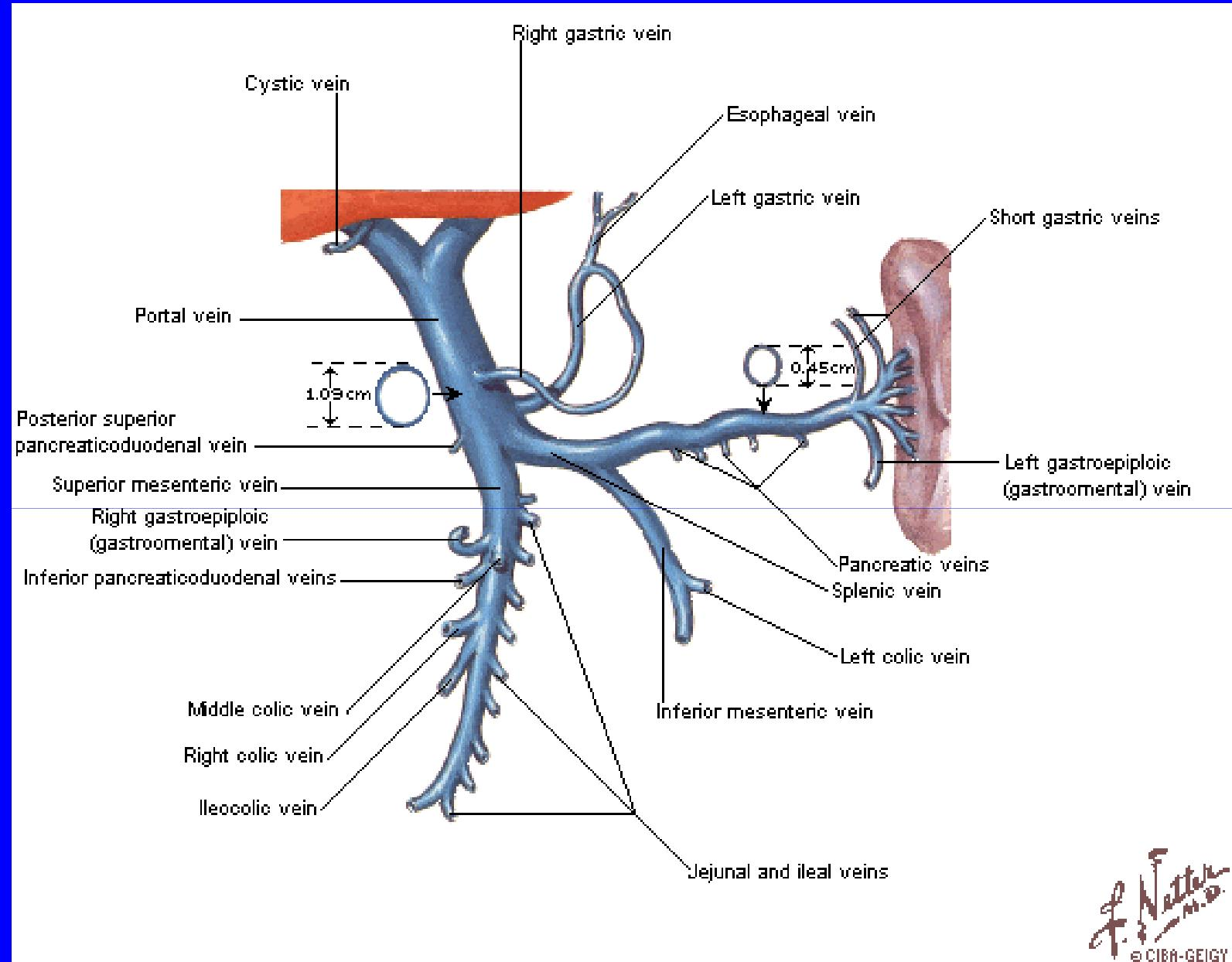

J. Nettekoven
© CIBA-GEIGY



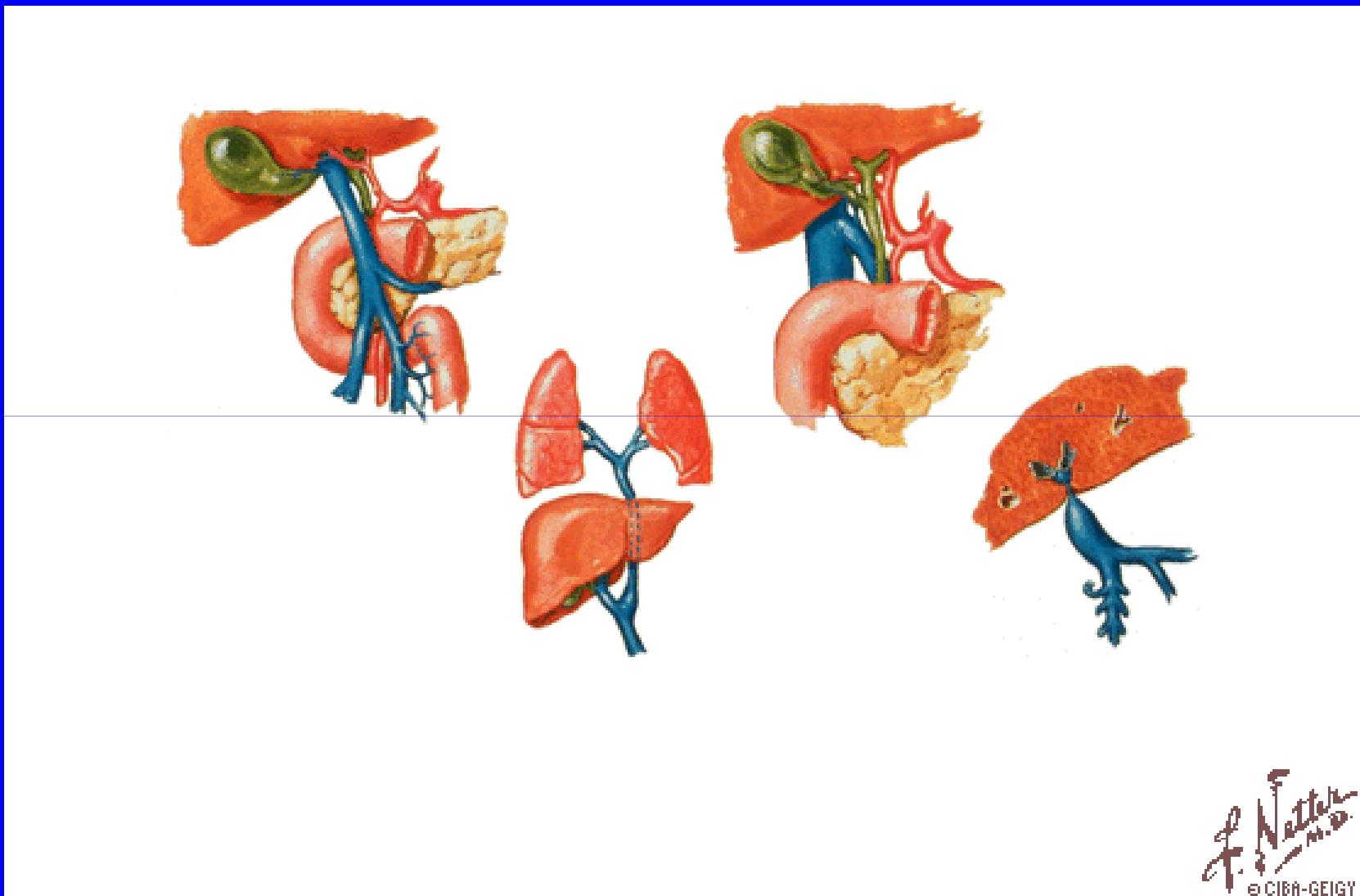

J. Nettekoven
© CIBA-GEIGY

